# When should a Nephrologist suspect a mitochondrial disease?

# Teresa Cavero<sup>1</sup>, Cristina Rabasco<sup>1</sup>, Aida Molero<sup>2</sup>, Alberto Blázquez<sup>3</sup>, Eduardo Hernández<sup>1</sup>, Miguel A. Martín<sup>3</sup>, Manuel Praga<sup>1</sup>

<sup>1</sup> Servicio de Nefrología. Hospital Universitario 12 de Octubre. Madrid (Spain); <sup>2</sup> Servicio de Anatomía Patológica. Hospital Universitario 12 de Octubre. Madrid (Spain); <sup>3</sup> Servicio de Bioquímica Clínica. Laboratorio de Enfermedades Mitocondriales. Hospital Universitario 12 de Octubre. Instituto de Investigación Hospital 12 de Octubre (i+12). Centro de Investigación. Madrid (Spain)

#### Nefrologia 2015;35(1):6-17

doi:10.3265/Nefrologia.pre2014.Sep.12728

#### ABSTRACT

Mitochondrial diseases, taking into account those that affect the processes of the respiratory chain (RC) and mitochondrial oxidative phosphorylation system (OXPHOS), make up a relatively frequent group within rare diseases that usually have multisystem involvement, a very variable phenotypic expression and a complex genetic base. Renal involvement is uncommon, with the tubule being the most affected, specifically its proximal portion, developing into full Toni-Debré-Fanconi syndrome in the most serious cases. However, in some cases the glomerulus is involved, fundamentally in focal segmental glomerulosclerosis form (FSGS), expressed by proteinuria and renal failure. It is important that the Nephrologist keeps in mind the possibility of a mitochondrial disease in patients with this type of renal involvement that present clinical data with these characteristics, especially diabetes mellitus and deafness. In cases with FSGS, a correct diagnosis will avoid the inappropriate use of immunosuppressive medication. Specific treatments do not exist for the majority of mitochondrial diseases, but it is likely that the intense research that currently exists for these diseases will eventually produce effective treatment possibilities.

Keywords: Mitochondrial disease. Focal segmental glomerulosclerosis.

#### INTRODUCTION

Human mitochondrial deoxyribonucleic acid (mtDNA) is a double-stranded circular molecule that contains 37 genes (Figure 1). Of these genes, 24

**Correspondence:** Teresa Cavero Servicio de Nefrología. Hospital Universitario 12 de Octubre. 28019, Madrid. (Spain). tcaveroescribano@gmail.com

# ¿Cuándo debe sospechar un nefrólogo una enfermedad mitocondrial?

#### RESUMEN

Las enfermedades mitocondriales, considerando aquellas que afectan a los procesos de la cadena respiratoria (CR) y fosforilación oxidativa mitocondrial (OXPHOS), constituyen un grupo relativamente frecuente dentro de las enfermedades raras que habitualmente tienen afectación multisistémica, una expresión fenotípica muy variable y una base genética compleja. La afectación renal es poco común, siendo el túbulo, y más concretamente su porción proximal, el principal afectado, desarrollándose un síndrome de Toni-Debré-Fanconi completo en las formas más graves. No obstante, en algunos casos existe afectación glomerular, fundamentalmente en forma de glomeruloesclerosis segmentaria y focal (GESF), manifestada por proteinuria e insuficiencia renal. Es importante que el nefrólogo tenga presente la posibilidad de una enfermedad mitocondrial en pacientes con esta forma de afectación renal que presenten datos clínicos acompañantes característicos, sobre todo diabetes mellitus y sordera. En los casos con GEFS, un diagnóstico correcto evitará el uso inapropiado de medicación inmunosupresora. No existen tratamientos específicos para la mayoría de las enfermedades mitocondriales, pero es probable que la intensa investigación actualmente existente sobre estas patologías lleve finalmente a posibilidades terapéuticas eficaces.

**Palabras clave:** Enfermedad mitocondrial. Glomeruloesclerosis segmentaria y focal.

encode mitochondrial translation machinery proteins, 22 transfer ribonucleic acids (tRNAs), one for each amino acid except leucine and serine, which contain 2 tRNAs and 2 ribosomal ribonucleic acids (rRNA). The remaining genes encode 13 polypeptides that are part of the enzyme complexes of the respiratory chain (RC). Genes MTND1 – MTND6 and MTND4L are part of complex I (NADH-coenzyme Q oxidoreductase), the MTCYB gene, cytochrome b of complex III

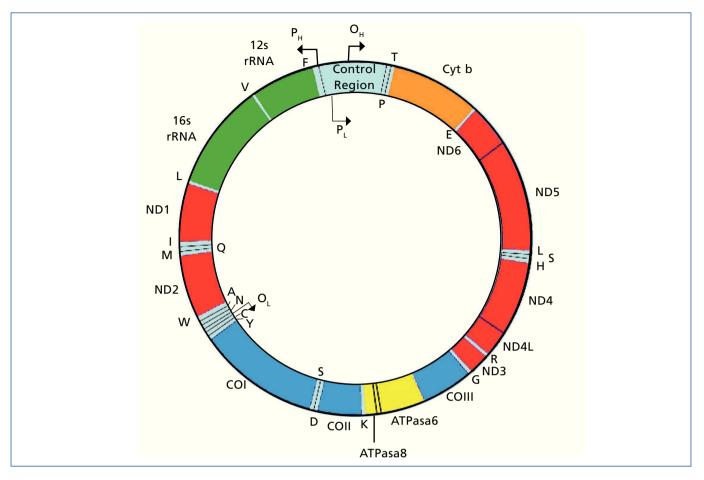

#### Figure 1. Mitochondrial DNA Molecule.

Map of the 16,569 bps of mtDNA. It shows the genes that encode proteins for the seven subunits of complex I (ND), the three subunits of cytochrome oxidase (CO), cytochrome b (Cyt b), and the two subunits of ATP synthetase (ATPase 6 and 8). *Modified figure from www.mitomap.org* 

(ubiquinol-cytochrome C reductase), genes MTCO1, MTCO2 and MTCO3, of complex IV (cytochrome oxidase). Finally, genes MTATP6 and MTATP8 of Complex V (ATP synthase). Complex II (succinate dehydrogenase) is exclusively formed by subunits encoded in nuclear DNA (nDNA). Most of the assembly and structural proteins of the CR complexes, such as those involved in mtDNA maintenance processes or biogenesis, are encoded by nuclear genes and imported into mitochondria<sup>1</sup>. Therefore, we can deduce that mitochondrial disorders may be due to sporadic or inherited mutations in both mtDNA and nDNA. The form of inheritance will depend on the location of the mutation, as discussed below.

Kidney disorders described as mitochondrial diseases include a wide spectrum whose most frequent target are tubular cells, due to the high energy expenditure required for ion exchange in these cells, which becomes apparent as proximal tubulopathy, distal tubulopathy or renal tubular acidosis. However, there are ever more frequent cases described in the literature of glomerular involvement in the form of focal segmental glomerulosclerosis (FSGS)<sup>2-20</sup> and other less frequent glomerulopathies such as minimal change disease<sup>13,14</sup>, IgA<sup>11</sup> nephropathy or extracapillary glomerulonephritis<sup>21</sup>. Cystic renal diseases have also been described<sup>12,22,23</sup>.

#### MITOCHONDRIAL DISEASES DUE TO MTDNA MUTATIONS

Mitochondria are inherited exclusively through the maternal line, so that mutations in mitochondrial genome will be transmitted from mother to child without paternal contribution. Unlike nDNA, mtDNA has thousands of copies within a cell and mutated DNA can coexist with normal DNA; this state is known as heteroplasmy. Clinical manifestations of mitochondrial disease will occur when the mutated DNA exceeds a limit determined by the energy requirements of each cell, causing cell dysfunction<sup>24</sup>. For these reasons, mitochondrial diseases have a wide

variability in phenotype expression even within the same family.

Mutations that occur in the mitochondrial genome can be point mutations, small and large deletions and duplications. Since the mitochondrial genome is very susceptible to mutation, it has a large number of neutral or adaptive gene variants, known as polymorphisms. Other mutations, a good portion of them heteroplasmic, are deleterious, especially those occurring in the 13 proteins encoded in the mitochondrial genome or rRNA and tRNA. Although most mitochondrial diseases caused by mutations in mtDNA are maternally inherited, some are sporadic, because they occur during oogenesis or early embryogenesis, the most well-known are large (unique) simple mtDNA deletions.

# Maternally inherited diabetes and deafness (MIDD)

Maternally inherited diabetes and deafness is one of the most common mitochondrial diseases. As its name indicates, patients have non-insulin dependent diabetes mellitus (NIDDM) produced by a decrease in insulin release from beta pancreatic cells as well as a slowly progressive sensorineural hearing loss. Other accompanying clinical manifestations are cardiomyopathies (hypertrophic or dilated), cardiac conduction disorders in the form of blocks or arrhythmias<sup>10</sup>, proximal myopathy or fundus alterations, such as pigmented maculopathy, which on rare occasions can decrease visual acuity. About 80% of patients have sensorineural hearing loss or diabetes at the time of diagnosis<sup>2-14,25</sup>. The most commonly found mtDNA mutation in this disease is a point mutation (m.3243A>G), in the MT-TL1 [tRNALeu<sup>(UUR)</sup>] gene, leading to inadequate translation of mitochondrial proteins that form CR subunits. Regarding renal involvement, cases of interstitial nephritis<sup>12,26</sup>, polycystic kidney<sup>12</sup> and FSGS have been described<sup>2-14,25</sup>.

The association between FSGS and mitochondrial disease is not yet well known in nephrology. Early diagnosis of this form of renal involvement is particularly important to prevent patient exposure to ineffective and often toxic immunosuppressive therapies. In addition to knowledge of the disorder, it is essential, for early diagnosis, to have the patient's complete clinical history and to carry out a physical examination to detect characteristic clinical signs of these disorders, which we summarise in Table 1. In this form of FSGS, the most frequent presentation is non-nephrotic proteinuria with poor response to antiproteinuric treatment, which slowly progresses to end-stage renal disease (ESRD). Approximately 50% of patients will develop ESRD in the first ten years after diagnosis. Because of the association of deafness and renal disease, these patients can be misdiagnosed with Alport disease. The absence of haematuria in this form of FSGS is important for differential diagnosis, since haematuria is a constant finding in Alport disease.

On histological exam, neither the FSGS lesions observed by optical microscopy nor the absence of immune complex deposition by immunofluorescence (IF) make it possible to suspect a secondary form of mitochondrial disease, since no subtype is predominant. However, when there is sufficient material available for electron microscopy, it is frequently possible to see abnormal mitochondria of different shapes and cristae with distortion of the inner membrane and ridges (Figure 2). Accumulations of these mitochondria are located in the tubular cells and podocytes, but are absent in capillary mesangial and endothelial cells. In addition, podocytes are frequently binucleate and undergo focal pedicel fusion. Another striking frequently observed disorder is hyalinosis of smooth muscle cells of afferent arterioles and small arteries. Indeed, according to microscopic findings two pathophysiologic mechanisms for FSGS have been hypothesised in this disease, which are still to be elucidated. On the one hand, the authors who found intense arteriolar hyalinosis in renal biopsies consider that glomerular sclerosis could be due to an alteration in the self-regulation mechanism that would lead to excessive glomerular pressure and consequent hyperfiltration<sup>7,9</sup>. As in MELAS (Mitochondrial encephalomyopathy, Lactic Acidosis and Stroke-like Episodes), these authors believe that the main damage occurs at the level of the vascular smooth muscle, where abnormal mitochondria have also been found<sup>27</sup>. However, the authors who found megamitochondria at podocyte level<sup>8,10-13,25</sup> speculate that glomerular injury is produced by direct podocyte damage secondary to mitochondrial dysfunction in these cells.

Below we summarise three clinical cases diagnosed between the years 2012-2014 in the Nephrology Service of the 12 de Octubre Hospital, including, the most frequent clinical symptoms of this disease and, confounding diagnostic facts that may arise.

**First case**<sup>14</sup>: a 38-year-old male patient, with a history of NIDDM and hypertension (HTA) of three years of evolution, hypertrophic cardiomyopathy, and sensorineural hearing loss from youth. The patient is referred to the nephrology clinic due to non-nephrotic proteinuria and chronic renal failure with creatinine

 Table 1. Most common clinical manifestations and complementary laboratory tests recommended in patients with suspected MIDD (maternally inherited diabetes and deafness)

#### CLINICAL SYMPTOMS

Endocrine: non-insulin dependent DM that can progress to insulin dependent, non-autoimmune hypothyrodism, hyper or hypoparathyroidism

Ear nose and throat: hypoacusia or neurosensoiral deafness, peripheral vertigo

Cardiological: hypertrophic or dilated cardiomyopathies, conduction disorders (blocks or arrhythmias)

Kidney: most frequently non-nephrotic proteinuria, rare nephrotic syndroms; tubulopathies such as Toni-Debré-Fanconi or Bartter syndoromes; tubulointerstitial nephritis

Eyes: pigmented macular dystrophy

Musculoskeletal: proximal myopathy

Neurological: headache

**COMPLEMENTARY TESTS** 

- Blood: Glycated haemoglobin, glucose, oral glucose overload test
- Glomerular filtration rate
- CPK
- Lactic acid (frecuently normal in this disease)
- Urine: 24 hour Proteinuria
  - Amino acids, glucosuria, pH
  - Urinary sediment (absence of haematuria)

Cardiological: Echocardiogram, electrocardiogram and Holter

Audiometry: Neurosensorial hypoacusia

Fundoscopy: Pigmented maculopathy

Neuroimaging: Cerebral CT (calcifications in basal ganglia)

**Biopsies:** Kidney: abnormal mitochondria by electron microscopy (podocytes, tubules) Muscle: ragged red fibres

Genetic study: ADNmt or ADNn in peripheral blood leucocytes, biopsy tissue or saliva.

mtDNA: mitochondrial Deoxyribonucleic Acid; nDNA: Nuclear deoxyribonucleic acid; CPK: Creatine phosphokinase; DM: Diabetes mellitus; DMC: Dilated myocardiopathy; HMC: Hypertrophic myocardiopathy; ORL: Oto-Rhyno-Laryngeal; CT: Computerised tomography

of 2.4mg/dl, and suspected Alport syndrome. Family history: his mother is diabetic, with hearing loss and chronic renal failure of unknown aetiology. After a thorough study, including urine sediment without microhaematuria, and negative autoimmunity and serological tests for hepatitis B, hepatitis C and human immunodeficiency virus, a kidney biopsy is performed. This shows eight glomeruli, of which three are sclerotic, two present focal segmental sclerosis lesions with hyalinosis, two marked capsular fibrosis and the others slight mesangial hypercellularity. In addition, there is intense arteriolar subendothelial hyalinosis with marked lumen reduction. IF is negative and ultrastructurally megamitochondrias were observed in the podocytes (Figure 2 A and Figure 2 C). Due to the association of NIDDM, deafness,

kidney disease and hypertrophic cardiomyopathy in a patient who also has a sediment without haematuria, mitochondrial disease is suspected and confirmed after a genetic study.

**Second case**<sup>14</sup>: 19-year-old woman with a history of high blood pressure, sensorineural hearing loss from youth, non-autoimmune hypothyroidism and pigmented maculopathy of the fundus, with no relevant family history. The patient is referred to nephrology due to non-nephrotic proteinuria. Studies performed included urinary sediment without microhaematuria, negative autoimmunity and serology tests. At that time, a kidney biopsy puncture was performed which yielded insufficient material. And was therefore repeated 5 years later. This new biopsy has eight optically

normal glomeruli, IF with no relevant findings and an electron microscopy image not compatible with Alport disease, with megamitochondria showing ridge distortion and an unstructured inner matrix (Figure 2 B and Figure 2 D). In her third pregnancy (during the first two she suffered early miscarriages) the patient develops diabetes and massive nephrotic syndrome. With a probable diagnosis of FSGS decompensated by pregnancy, treatment with steroids and tacrolimus is initiated, in spite of which adequate control of nephrotic syndrome is not achieved and impaired renal function is evident. Finally, it was decided to terminate the pregnancy due to foetal distress and risk for the mother's life. Proteinuria returned to non-nephrotic levels and renal function to normal, so immunosuppression was suspended. Once again, in view of the association of diabetes, deafness, steroidresistant nephrotic syndrome (SRNS) and pigmented maculopathy of the fundus, we requested a genetic study for mitochondrial disease, to confirm our clinical suspicion.

Third case: a 66-year-old woman, diabetic from 34 years of age, currently insulin-dependent with sensorineural hearing loss and significant family burden of type 2 diabetes mellitus on the maternal side. She was referred to the nephrology clinic due to non-nephrotic proteinuria with normal renal function. Because the patient does not have diabetic retinopathy of the fundus, but does have diabetes, deafness and proteinuria with a family history on the maternal side, we requested a genetic study for mitochondrial disease, which, once more confirmed our clinical suspicions. No renal biopsy was performed.

In all three cases, the symptoms were similar: diabetic patient, with hearing loss and renal involvement, non-nephrotic proteinuria and sediment without microhaematuria. Genetic studies showed the same mutation in mtDNA (m.3243A>G in the tRNA<sup>Leu(UUR)</sup>), with very different levels of DNA heteroplasmy in peripheral blood (79% first case, 37% second case and 17% third) detected by direct Sanger sequencing of the MTTL1 gene and quantified by polymerase chain reaction and restriction analysis (PCR-RFLP) of a 1000 DNA chip in an Agilent Technologies 2100 Bioanalyzer, which confirmed diagnosis of MIDD. This variability may be due to a high index of mitotic replacement in white blood cells (WBC) and mitotic segregation of mtDNA. Post-mitotic tissues would be more reliable for these studies. Musculoskeletal system or slowly mitosis cells, such as urinary sediment cells. In all three cases, we began treatment with renin-angiotensin system blockers with very little response as far as proteinuria reduction. The first case, after five years of follow-up, continues with creatinine levels of 2.4mg/dL and non-nephrotic

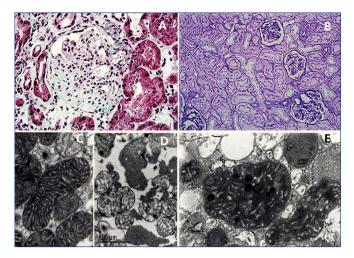

#### Figure 2. Pathological anatomy.

A) Masson (40X): Focal segmental glomerulosclerosis. B) PAS (20X): Four glomeruli of normal aspect. C) Electron microscope (EM): Megamitochondrias in podocytes with cristae and inner matrix distortion. D) EM: Normal mitochondrias. E) EM: Megamitochondrias in podocytes with marked distortion of cristae and increased internal matrix osmiophilia.

proteinuria. The second case, after sixteen years of evolution, has a normal renal function with nonnephrotic proteinuria. The third case, under followup since 2011, has normal renal function and nonnephrotic proteinuria.

In Table 2 we summarise the published clinical series of cases of MIDD and FSGS. Of the 135 patients included in the published papers, 106 (78.5%) had MIDD. Of these 135 patients, in 9 (4) there was no description of presence or absence of hearing loss, but 120 of the remaining 126, did suffer from hearing loss (95.2%). Regarding renal involvement, only 51 patients had proteinuria, and in 4 the degree of this was not specified. Of the remaining 47 patients, 40 (85.1%) had non-nephrotic proteinuria, and 7 (14.9%), nephrotic proteinuria. Only three patients presented a full nephrotic syndrome. In the data obtained from 83 patients, the first symptom of the disease was sensorineural hearing loss in 49 patients (59%), diabetes in 25 (30.1%) and proteinuria in 9 (10.8%). 42.3% (22/52) of those who showed renal involvement ended in dialysis during followup. Of the 11 patients reported to have received renal transplant (3,7,9,12), as was to be expected, none had disease relapse in the graft. However, none of the above publications were designed to describe their evolution.

# Mitochondrial Encephalomyopathy, lactic acidosis and stroke-like episodes (MELAS)

MELAS syndrome is an encephalomyopathy with lactic acidosis and stroke-like episodes with seizures and

 Table 2. Review of cases of maternally inherited diabetes and deafness with renal involvement in the form of focal segmental glomerulosclerosis

Authors	No of cases	DM	Hypoacusia	Proteinuria	PD	TxR	PA
Manonvier et al. <sup>2</sup> , 1995	40	17/40	40/40	DN	15/40 (IRC, non-specific if HD)	DN	1/15 FSGS
Jansen et al. <sup>3</sup> , 1997	4	4/4	4/4	4/4 Non-specific proteinuria	4/4	4/4	2/4 FSGS
Kurogouchi et al. <sup>4</sup> , 1998	1	No	Yes	Non-nephrotic	Yes	No	FSGS
Nakamura et al.⁵, 1999	9	9/9		1/9 Nephrotic 8/9 Non-nephrotic	4/9	No	1/9 FSGS
Cheong et al. <sup>6</sup> , 1999	1	Sí	Yes	DN	Yes	No	FSGS
Doleris et al. <sup>7</sup> , 2000	4	4/4	3/4	1/4 Nephrotic 3/4 Non-nephrotic	2/4	2/4	4/4 FSGS (arteriolar hyalinosis)
Hotta et al. <sup>8</sup> , 2001	4	2/4	1/4	4/4 Non-nephrotic	1/4	DN	4/4 FSGS (abnormal mitochondria)
Guillausseau et al.º, 2001	54	54/54	53/54	10/13 Microalbuminuria 3/13 Non-nephrotic	2/13	1	3/3 FSGS (arteriolar hyalinosis)
Takeda et al. <sup>10</sup> , 2002	1	Yes	No	Nephrotic	Yes	DN	FSGS (abnormal mitochondrias)
Yamagata et al. <sup>11</sup> , 2002	2	No	2/2	DN	DN	No	2/2 FSGS (abnormal mitochondria)
Guéry et al. <sup>12</sup> , 2003	9	9/9	9/9	3/9 Nephrotic 6/9 Non-nephrotic	5/9	4/7	2/5 FSGS (abnormal mitochondria) 3/5 NTI
Dinour et al. <sup>13</sup> , 2004	2	1/2	2/2	2/2 Non-nephrotic	1/2	No	1/2 ECM (abnormal mitochondria)
Löwik et al. <sup>25</sup> , 2004	1	Yes	Yes	Nephrotic	No	No	FSGS (abnormal mitochondria)
Cavero et al. <sup>14</sup> , 2014	3	3/3	3/3	3/3 Non-nephrotic	0/3	No	1/2 FSGS and 1/2 ECM (abnormal mitochondria)

DM: diabetes mellitus; PD: periodic dialysis; RTx: renal transplantation; PA: pathological anatomy; ND: no data; TIN: tubulointerstitial nephritis; MCD: minimal change disease; FSGS: focal segmental glomerulosclerosis.

dementia. A number of different mutations have been associated with this syndrome (www.mitomap.org), although in 80% of cases it is due to the aforementioned mutation (m.3243A> G in tRNA<sup>Leu(UUR)</sup>)<sup>28</sup>. As with MIDD syndrome, the most characteristic renal disorder is FSGS<sup>29</sup>, although tubular pathologies and interstitial nephritis have also been described.

#### **Kearns-Sayre**

Syndrome characterised by chronic progressive external ophthalmoplegia, ptosis, abnormal heart rhythms, diabetes, deafness, pigmented retinopathy and cerebellar anomalies, that, at times, are accompanied by renal involvement, especially tubular

Mutation	Gene	Renal involvement	Extrarenal disorders	References
UTACIONES PUNTUA	LES			
3243A>G	tRNA <sup>Leu</sup>	FSGS	MELAS, MIDD	2-13, 25, 29
		TIN	MELAS, MIDD	12, 26
586A>G	tRNA <sup>Phe</sup>	TIN	MELAS	31
608G>A	tRNA <sup>Phe</sup>	TIN	MELAS	32
3242A>G	tRNA <sup>Leu</sup>	ATR type 4	Cardiomyopathy, hypotonia, lactic acidosis	33, 15
4269G>A <i>tRNA</i> <sup>//e</sup>		FSGS	Encephalomyopathy, cardiomyopathy, deafness, epilepsy	34
5656G>A	5656G>A		Heart conduction disorders, pigmented retinopathy, psychiatric disorders	16
5728G>A	5728G>A tRNA <sup>Asn</sup>		Mental retardation, growth retardation, ataxia, myopathy	17
5843G>A	$tRNA^{Tyr}$	FSGS		35
12425delA ND5		Renal glomerulocystic disease	Lactic acidosis, myopathy, pigmented retinopathy	22
8344G>A	tRNA <sup>Lys</sup>	Aminoaciduria	MERRF	18
13513A>G	ND5	FSGS	MELAS/CPEO	36
Size of deletion	Location	Renal involvement	Extrarenal disorders	References
ELETIONS				
2608-pb	10598-13206	TIN		37
2800-pb	10000-12800	Proximal tubulopathy	Megaloblastic anaemia	38
3500-pb	ND5 gene region	Proximal tubulopathy	Pearson	19
4900-pb		FSGS	Ptosis, ophthalmoplegia, delayed development	39
4977-pb	8469-13447	Proximal tubulopathy	Pearson, DM	19
4977-pb	8469-13447	FSGS, IgAN	Deafness	11
5700-pb	8400-14100	Proximal tubulopathy	Hypoplastic anaemia, DM	40
6000-pb	6000-12000	Proximal tubulopathy	MELAS	41
7315-pb	7325-14639	Proximal tubulopathy	Seizures, lactic acidosis	42
7400-pb	8648-16702	Proximal tubulopathy	Corneal dystrophia	20
7500-pb	6100-13600	FSGS and RTA	KSS	30
8000-pb	7485-15519	Distal tubulopathy	Endocrine pathologies, encephalomyopathies	43
8661-pb	6800-15600	Bartter-like	KSS	28

Table 3. Renal diseases associated with mutations in mitochondrial deoxyribonucleic acid

In the first part of the table, we have listed mitochondrial diseases due to a point mutation (substitution or deletion of a nucleotide) in mtDNA. The number between the two capital letters indicates the location of the mutation in the mitochondrial genome. In the second part of the table, we have listed mitochondrial diseases due to base pair deletions. In the first column, the number of base pairs of the deletion is indicated. In the second column the location in the mitochondrial genome where such deletions have been described. FSGS: focal segmental glomerulosclerosis; TIN: tubulointerstitial nephropathy; RTA: renal tubular acidosis; MELAS: mitochondrial encephalomyopathy lactic acidosis and stroke-like episodes; MIDD: maternally inherited diabetes and deafness; MERRF: myoclonic epilepsy with ragged red fibres; CPEO: chronic progressive external ophthalmoplegia; KSS: Kearns-Sayre syndrome; del: deletion; -BP: Base pairs; DM: diabetes mellitus; IgAN: IgA nephropathy.

pathologies<sup>28,30</sup>, although glomerular disorders have also been described<sup>30</sup>. This mitochondrial disease is usually caused by large deletions at mtDNA levels (Table 3). Martín-Hernández et al. published a series of 42 patients with mitochondrial disease, 21 of whom had renal involvement. Of these, 6 showed well-defined

Table 4. Re	nal diseases associated with mutations	in nuclear deoxyribonuc	leic acid		
Gene	Function	Renal involvement	Extra-renal involvement		
Coenzyme	Q10 biosynthesis				
COQ2	CoQ10 biosynthesis	SRNS	Progressive encephalopathy		
COQ6	CoQ10 biosynthesis	SRNS	Deafness, seizures		
COQ9	CoQ10 biosynthesis	Proximal tubulopathy	Lactic acidosis, encephalopathy		
PDSS2	CoQ10 biosynthesis	SRNS	Progressive encephalopathy		
Translation	of mitochondrial proteins				
SARS2	Seril TRNA synthetase	CKD, distal tubulopathy	HUPRA syndrome		
MRPS22	Ribosomal protein	Tubulopathy	Cardiomyopathy, hypotonia		
POLG	DNA polymerase	Proximal tubulopathy	Age associated phenotypes		
Assembly a	and operation of the respiratory chain				
BCS1L	Complex III assemblage factor	Proximal tubulopathy, TIN	Encephalopathy and liver failure		
SURF1	Citochrome C oxidase biogenesis	Renal tubular acidosis	Leigh syndrome		
COX10	Citochrome C oxidase assemblage protein	Proximal tubulopathy	Encephalopathy, cardiomyopathy, Leigh syndrom		
TMEM70	Complex V assemblage	Renal tubular acidosis	Myocardioencephalopathy		
ETHE1	Sulfur dioxenase biogénesis	SRNS	Methylmalonic encephalopathy		
Mitochond	rial proteins post-translation processin	g			
XPNPEP3	Aminopeptidase	Nephronoptisis			
ADNmt de	pletion syndrome				
MPV17	Mitochondrial internal membrane protein	FSGS	Hypoacusia		
C10orf2	DNA helicase	Proximal tubulopathy	Liver failure		
SUCLA2	Subunit $\beta$ , uccinate-CoA ligase	Methylmalonic aciduria	Leigh syndrome		
SUCLG1	Subunit β, succynil-CoA synthetase	Methylmalonic aciduria	Encephalomyopathy		
RRM2B	Ribonucleotide reductase subunit	Proximal tubulopathy	Encephalomyopathy, hypomyelinisation		
DGUOK	Deoxiguanosine kinase	Cystinuria	Liver and cerebral disease		

CoQ10: Coenzyme Q10; SRNS: steroid-resistant nephrotic syndrome; RTA: renal tubular acidosis; CKD: chronic kidney disease; TIN: tubulointerstitial nephritis; Tubulopathy: tubulopathy not specified by the authors.

Gene: nuclear DNA gene affected by the mutation.

Function: normal function of the protein expressed by the gene of the previous column.

Renal involvement: Renal involvement as a result of a mutation of a gene in the first column.

Extrarenal involvement: systemic involvement due to the mutation of a gene in the first column.

renal disease: 3 Toni-Debré-Fanconi syndromes within a Pearson syndrome, one patient a Kearns-Sayre syndrome and the last patient presented this syndrome secondary to a mutation in the BCS1L gene. In the remaining case, the patient had a nephrotic syndrome secondary to FSGS due to a deficiency of CR complex III<sup>44</sup>.

#### Pearson

Syndrome that appears in childhood and typically takes the form of sideroblastic anaemia, exocrine pancreatic failure and renal involvement similar to that seen in Kearns-Sayre syndrome<sup>19</sup>. Large deletions of mtDNA as causes of this disease have also been reported.

# MITOCHONDRIAL DISEASES DUE TO NDNA MUTATIONS

Contrary to mtDNA mutations, mutations in nDNA exhibit Mendelian inheritance, although autosomal dominant and X-linked mutations are known, most are autosomal recessive and therefore, patients' siblings, and not their parents, may present the disease.

#### **Coenzyme Q10 biosynthesis**

Primary defects of coenzyme Q, intermediary redox substrate of complex I, II and III of the CR, are associated with a decrease in mitochondrial oxidative phosphorylation (OXPHOS) that primarily affects the kidneys with little

extrarenal expression. The mechanism by which these mutations affect the kidney, specifically the podocyte but not tubular cells, and not other more strongly OXPHOS dependent organs, is still unknown. Six cases have been described with COQ2<sup>21,45,46</sup> gene mutations, suffering from SNCR and progressive encephalopathy; 11 more cases with COQ6 gene mutations also showing SNCR associated with deafness and seizures<sup>47</sup>; and 2 more cases, one with a PDSS2 mutation suffering from SNCR and encefalopathy<sup>48</sup>, and one with a COQ9 mutation suffering from encephalopathy and renal tubulopathy<sup>49</sup> (Table 4). The most important characteristic of this set of mutations is that they cause the only mitochondrial diseases with good response to treatment with supplemental oral coenzyme Q. Regarding renal involvement, proteinuria improves with early diagnosis and treatment when there is no chronic renal damage. Some published cases failed to demonstrate these benefits because treatment was initiated when renal damage was advanced<sup>50,51</sup>. However, Montini et al.<sup>52</sup> described a 12-month-old girl with a COQ2 gene mutation who showed initial symptoms of a full nephrotic syndrome and impaired renal function. After immediately starting supplementary treatment (coenzyme Q10 30mg/kg/day) she showed progressive recovery, achieving normal renal function and non-nephrotic proteinuria, which continue after 50 months follow-up<sup>52</sup>.

#### Translation of mitochondrial proteins

The aminoacyl tRNA synthetases required for mitochondrial tRNA aminoacylation, are encoded in the nuclear genome. Of the 20 tRNA synthetases, only one has been associated with renal disease, serilARNt synthetase. SARS2 gene mutations encoded by this aminoacyl synthetase, cause a syndrome known as HUPRA (hyperuricemia, pulmonary hypertension, renal failure and alkalosis) with renal failure and distal renal tubular dysfunction (Table 4)<sup>53</sup>.

The mitochondrial genome encodes two rRNA molecules; however, all ribosomal subunit proteins are encoded in the nuclear genome, so that mutations at that level cause mitochondriopathies. Mutations in MRPS22 ribosomal protein have been associated with renal tubular disease in a patient with cardiomyopathy and hypotonia (Table 4).

# Assembly and operation of the respiratory chain

CR defects due to mutations in different genes encoded in the nuclear genome lead to decreased complex activity, mainly, of complexes III and IV. Mutations in BCS1L, the mitochondrial assembly factor necessary for the assembly of complex III<sup>54</sup>, or in SURF1 gene encoding a protein involved in the biogenesis of complex IV, or mutations in the COX10 gene, the assembly factor for this last complex, have been described in children with renal tubular acidosis proximal tubulopathy and other systemic disorders. In addition, mutations in TMEM70 gene encoding a protein of the baseline membrane for the function of V complex were associated with hypoplastic kidneys in 5 of 25 neonates also suffering from hypotonia, cardiomyopathy and lactic acidosis (Table 4).

# Posttranslational processing of mitochondrial proteins and mtDNA depletion syndromes

Defects in post-translational processing of mitochondrial proteins as well as mtDNA depletion syndromes have been associated with renal disease in rare cases, causing tubular atrophy with interstitial fibrosis and chronic renal failure and proximal tubular dysfunction, respectively (Table 3)<sup>44</sup>.

#### **DIAGNOSTIC ORIENTATION**

Knowledge of the association between mitochondrial disease and renal disease is very important, especially in cases of nephrotic syndrome or FSGS, in which diagnosis of mitochondrial disease prevents exposure of patients to immunosuppressive therapy, also in those cases in which the mutation affects biosynthesis of coenzyme Q10, where early treatment with said cofactor can prevent progression of kidney disease and death.

As is the case with any genetic disease, the existence of relatives with similar clinical conditions should make us think of a mitochondrial disease, although, at times, the wide fenotype variability of these disorders can make our job difficult. According to the location of the mtDNA or nDNA mutation, inheritance will be exclusively maternal and we must search for affected relatives on the mother's side of the family, but in the case of an autosomal recessive inheritance we must look for the disease in siblings; bearing in mind that large deletions of mtDNA usually occur spontaneously. In addition, another fact that should make us suspect mitochondrial disease with renal implication, is the involvement of various organs, especially the central nervous system and skeletal muscles in a patient with proximal tubulopathy, proteinuria or distal tubulopathy. Most mitochondrial diseases, although not all, also present lactic acidosis. Therefore, the presence of elevated lactic acid in blood and urine can help. It is important to remember that not all patients

### **KEY CONCEPTS**

- Mitochondrial diseases are a rare cause of renal disorders, but all nephrologists should be aware of their existence. Their prevalence may be higher than current estimates, since a large number of cases are not properly diagnosed.
- 2. They appear primarily as tubulopathies (Toni-Debré-Fanconi or Bartter-like type) or glomerular conditions (mainly focal segmental glomerulosclerosis).
- 3. The presence of extrarenal symptoms, especially MIDD, deafness, muscular and neurological disorders, must lead to suspicion of mitochondrial disease.
- 4. Maternal transmission or Mendelian inheritance (autosomal recessive), respectively, depend on the location of the mutation in the mitochondrial or nuclear DNA, respectively. A genetic study in peripheral blood will diagnose mitochondrial disease.
- 5. Although there are no specific treatments for most mitochondrial diseases, a correct diagnosis is crucial for prognosis and prevention of aggressive and ineffective treatments (e.g., immunosuppression in patients with glomerulosclerosis).

with deafness and renal disease are suffering from Alport syndrome and for a differential diagnosis between this syndrome and mitochondrial diseases analysis of urinary sediment is critical.

We must not forget that mitochondrial diseases can affect any organ and the presence of symptoms in some of them may be delayed or asymptomatic, so once we have a diagnosis we must request additional studies to determine overall disease burden: heart studies (echocardiogram, Holter) eye studies (fundoscopy, visual acuity), neurological studies (elecromyogram, SNC images), endocrine studies (thyroid hormones, glycaemia, etc.), renal studies (urinary sediment, proteinuria, excretion of calcium, magnesium sodium, potassium, amino acids, glucose, etc.), ear nose and throat studies (audiometry).

There is a software, www.simulconsult.com that compares findings in a patient with more than 5000 genetic diseases, helping to make a differential diagnosis in addition to suggesting additional tests to achieve the correct diagnosis.

#### **Conflicts of interest**

The authors declare the following potential conflicts of interest.

They receive grants from: This study was partially funded by research project PI12 / 01683 of the Health Institute Carlos III-Ministry of Economy and Competitiveness.

#### REFERENCES

- DiMauro S, Schon EA, Carelli V, Hirano M. The clinical maze of mitocondrial neurology. Nat Rev Neurol 2013;9(8):429-44.
- Manonvier S, Rötig A, Hannebique G, Gheerbrandt JD, Royer-Legrain G, Munnich A, et al. Point mutation of the mitochondrial tRNA(Leu) gene (A3243G) in maternally inherited hypertrophic cardiomyopathy, diabetes mellitus, renal failure, and sensorineural deafness. J Med Genet 1995;32(8):654-6.
- Jansen JJ, Maasen JA, Van Der Woude FJ, Lemmink HA, van den Ouweland JM, t' Hart LM, et al. Mutation in mitochondrial tRNALeu(UUR) gene associated with progressive kidney disease. J Am Soc Nephrol 1997;8:1118-24.
- Kurogouchi F, Oguchi T, Mawatari E, Yamaura S, Hora K, Takei M, et al. A case of mitochondrial cytopathy with a atypical point mutation for MELAS, presenting with severe focal-segmental glomerulosclerosis as main manifestation. Am J Nephrol 1998;18:551-6.
- Nakamura S, Yoshinari M, Doi Y, Yoshizumi H, Katafuchi R, Yokomizo Y, et al. Renal complications in patients with diabetes mellitus associated with an A to G mutation of mitochondrial DNA at the 3243 position of leucine tRNA. Diabetes Res Clin Pract 1999;44:183-9.
- Cheong HI, Chae JH, Kim HS, Park HW, Ha IS, Hwang YS, et al. Hereditary glomerulopathy associated with a mitochondrial tRNA(Leu) gene mutation. Pediatr Nephrol 1999;13:477-80.
- Moulonguet-Doleris LM, Hill GS, Chedin P, Nochy D, Bellanne-Chantelot C, Hanslik T, et al. Focal segmental glomerulosclerosis associated with mitochondrial cytopathy. Kidney Int 2000;58:1851-8.
- Hotta O, Inoue CN, Miyabayashi S, Furuta T, Takeuchi A, Taguma Y. Clinical and pathologic features of focal segmental glomerulosclerosis with mitochondrial tRNA Leu(UUR) gene mutatio. Kidney Int 2001;59:1236-43.

- 9. Guillausseau PJ, Massin P, Dubois-LaForgue D, Timsit J, Virally M, Gin H, et al. Maternally inherited diabetes and deafness: a multicenter study. Ann Intern Med 2001;134:721-8.
- 10. Segawa-Takaeda C, Takeda S, leki Y, Takazakura E, Haratake J, Wada T, et al. Focal glomerulosclerosis expanding from the glomerular vascular pole in a Japanese male with mitochondrial DNA mutation. Nephrol Dial Transplant 2002;17:172-4.
- Yamagata K, Muro K, Usui J, Hagiwara M, Kai H, Arakawa Y, et al. Mitochondrial DNA mutations in focal segmental glomerulosclerosis lesions. J Am Soc Nephrol 2002;13:1816-23.
- Guéry B, Choukroun G, Noël LH, Clavel P, Rötig A, Lebon S, et al. The spectrum of systemic involvement in adults presenting with renal lesion and mitochondrial tRNA(Leu) gene mutation. J Am Soc Nephrol 2003;14:2099-108.
- Dinour D, Mini S, Polak-Charcon S, Lotan D, Holtzman EJ. Progressive nephropathy associated with mitochondrial tRNA gene mutation. Clin Nephrol 2004;62:149-54.
- Cavero T, Molero A, Ramos E, Martínez MA, Bueno B, Conde JL, et al. Nefropatía crónica, hipoacusia neurosensorial y diabetes mellitus. NefroPlus 2014. In press.
- 15. Mimaki M, Hatakeyama H, Ichiyama T, Isumi H, Furukawa S, Akasaka M, et al. Different effects of novel mtDNA G3242A and G3244A base changes adjacent to a common A3243G mutation in patients with mitochondrial disorders. Mitochondrion 2009;9:115-22.
- Omos J, Zsurka G, Turi S, Ivanyi B. Familial mitochondrial tubulointerstitial nephropathy. Nephrol Dial Transplant 1999;14:785-6.
- 17. Meulemans A, Seneca S, Lagae L, Lissens W, De Paepe B, Smet J, et al. A novel mitochondrial transfer RNA(Asn) mutation causing multiorgan failure. Arch Neurol 2006;63:1194-8.
- Shoffner JM, Voljavec AS, Dixon J, Kaufman A, Wallace DC, Mitch WE. Renal amino acid transport in adults with oxidative phosphorylation diseases. Kidney Int 1995;47:1101-7.
- 19. Atale A, Bonneau-Amati P, Rötig A, Fischer A, Perez-Martin S, de Lonlay P, et al. Tubulopathy and pancytopaenia with normal pancreatic function: a variant of Pearson syndrome. Eur J Med Genet 2009;52(1):23-6.
- 20. Lee JJ, Tripi LM, Erbe RW, Garimella-Krovi S, Springate JE. A mitochondrial DNA deletion presenting with corneal clouding and severe Fanconi syndrome. Pediatr Nephrol 2012;27:869-72.
- 21. Diomedi-Camassei F, Di GS, Santorelli FM, Caridi G, Piemonte F, Montini G, et al. COQ2 nephropathy: a newly described inherited mitochondriopathy with primary renal involvement. J Am Soc Nephrol 2007;18:2773-80.
- 22. Alston CL, Morak M, Reid C, Hargreaves IP, Pope SA, Land JM, et al. A novel mitochondrial MTND5 frameshift mutation causing isolated complex I deficiency, renal failure and myopathy. Neuromuscul Disord 2010;20:131-5.
- 23. O'Toole JF, Liu Y, Davis EE, Westlake CJ, Attanasio M, Otto EA, et al. Individuals with mutations in XPNPEP3, which encodes a mitochondrial protein, develop a nephronophthisis-like nephropathy. J Clin Invest 2010;120:791-802.
- 24. DiMauro S, Schon A. Mitochondrial respiratory-chain disease. N Engl J Med 2003;348:2656-68.

- 25. Löwik MM, Hol FA, Steenbergen EJ, Wetzels JF, van den Heuvel LP. Mitochondrial tRNA Leu(UUR) mutation in a patient with steroid-resistant nephritic syndrome and focal segmental glomerulosclerosis. Nephrol Dial Transplant 2005;20:336-41.
- Hirano M, Konishi K, Arata N, Iyori M, Saruta T, Kuramochi S, et al. Renal complications in a patient with A-G mutation of mitochondrial DNA at the 3243 position of leucine tRNA. Intern Med 2002;41(2):113-8.
- 27. Ohama E, Ohara S, Ikuta F, Tanaka K, Nishizawa M, Miyatake T. Mitochondrial angiopathy in cerebral blood vessels of mitochondrial encephalomyopathy. Acta Neuropathol 1987;74:226-33.
- Emma F, Pizzini C, Tessa A, Di Giandomenico S, Onetti-Muda A, Santorelli FM, et al. "Bartter-like" phenotype in Kearns-Sayre syndrome. Pediatr Nephrol 2006;21:355-60.
- 29. Lau KK, Yang SP, Haddad MN, Butani L, Makker SP. Mitochondrial encephalopathy with lactic acidosis and strokelike episodes syndrome with hypothyroidism and focal segmental glomerulosclerosis in a paediatric patient. Int Urol Nephrol 2007;39:491-6.
- 30. Eviatar L, Shanske S, Gauthier B. Kearns-Sayre syndrome presenting as a renal tubular acidosis. Neurology 1990;40(11):1761-3.
- D'Aco KE, Manno M, Clarke C, Ganesh J, Meyers KE, Sondheimer N. Mitochondrial tRNA(Phe) mutation as a cause of end-stage renal disease in childhood. Pediatr Nephrol 2013;28:515-9.
- 32. Tzen CY, Tsai JD, Wu TY, Chen BF, Chen ML, Lin SP, et al. Tubulointerstitial nephritis associated with a novel mitochondrial point mutation. Kidney Int 2001;59:846-54.
- Wortmann SB, Champion MP, van den Heuvel L, Barth H, Trutnau B, Craig K, et al. Mitochondrial DNA m.3242G>A mutation, an under diagnosed cause of hypertrophic cardiomyopathy and renal tubular dysfunction? Eur J Med Genet 2012;55:552-6.
- Taniike M, Fukushima H, Yanagihara I, Tsukamoto H, Tanaka J, Fujimura H, et al. Mitochondrial tRNA(lle) mutation in fatal cardiomyopathy. Biochem Biophys Res Commun 1992;186:47-53.
- 35. Scaglia F, Vogel H, Hawkins EP, Vladutiu GD, Liu LL, Wong LJ. Novel homoplasmic mutation in the mitochondrial tRNATyr gene associated with atypical mitochondrial cytopathy presenting with focal segmental glomerulosclerosis. Am J Med Genet A 2003;123A:172-8.
- 36. Goto U, Nonaka I, Horai S. A mutation in the tRNA(Leu)(UUR) gene associated with the MELAS subgroup of mitochondrial encephalomyopathies. Nature 1990;348:651-3.
- Rötig A, Goutieres F, Niaudet P, Rustin P, Chretien D, Guest G, et al. Deletion of mitochondrial DNA in patient with chronic tubulointerstitial nephritis. J Pediatr 1995;126:597-601.
- Szabolcs MJ, Seigle R, Shanske S, Bonilla E, DiMauro S, D'Agati V. Mitochondrial DNA deletion: a cause of chronic tubulointerstitial nephropathy. Kidney Int 1994;45:1388-96.
- Güçer S, Talim B, Açan E, Korkusuz P, Ozen S, Unal S, et al. Focal segmental glomerulosclerosis associated with mitochondrial cytopathy: report of two cases with special emphasis on podocytes. Pediatr Dev Pathol 2005;8(6):710-7.
- Majander A, Suomalainen A, Vettenranta K, Sariola H, Perkkiö M, Holmberg C, et al. Congenital hypoplastic anemia, diabetes, and severe renal tubular dysfunction associated with a mitochondrial DNA deletion. Pediatr Res 1991;30:327-30.

- 41. Campos Y, García-Silva T, Barrionuevo CR, Cabello A, Muley R, Arenas J. Mitochondrial DNA deletion in a patient with mitochondrial myopathy, lactic acidosis, and stroke-like episodes (MELAS) and Fanconi's syndrome. Pediatr Neurol 1995;13:69-72.
- 42. Au KM, Lau SC, Mak YF, Lai WM, Chow TC, Chen ML, et al. Mitochondrial DNA deletion in a girl with Fanconi's syndrome. Pediatr Nephrol 2007;22:136-40.
- 43. Bruno C, Gandullia P, Santorelli FM, Biedi C, Carbone I, Bado M, et al. Tubulopathy, endocrinopathies and encephalomyopathy in a child with a novel large-scale mitochondrial DNA deletion. Clin Genet 2002;61:465-7.
- Martín-Hernández E, García-Silva MT, Vara J, Campos Y, Cabello A, Muley R, et al. Renal pathology in children with mitochondrial disease. Pediatr Nephrol 2005;20:1299-305.
- 45. Quinzii C, Naini A, Salviati L, Trevisson E, Navas P, Dimauro S, et al. A mutation in para-hydroxybenzoate-polyprenyl transferase (COQ2) causes primary coenzyme Q10 deficiency. Am J Hum Genet 2006;78:345-9.
- 46. Mollet J, Tiutgea I, Schelemmer D, Dallner G, Chretien D, Delahodde A, et al. Prenyldiphsophate synthase, subunit 1 (PDSS1) and OHbenzoate polyprenyltransferase (COQ2) mutations in ubiquinone deficiency and oxidative phsphorylation disorders. J Clin Invest 2007;117:765-72.
- 47. Heeringa SF, Chernin G, Chaki M, Zhou W, Sloan AJ, Ji Z, et al. COQ6 mutation in human patients produce nephritic syndrome with sensorineural deafness. J Clin Invest 2011;121:2013-24.
- 48. López LC, Schuelke M, Quinzii CM, Kanki T, Rodenburg RJ, Naini A, et al. Leigh syndrome with nephropathy and CoQ10 deficiency

due to decaprenyl diphsophate synthase subunit 2(PDSS2) mutations. Am J Hum Genet 2006;79:1125-9.

- 49. Duncan AK, Bitner-Glindzicz M, Meunier B, Costello H, Hargreaves IP, López LC, et al. A nonsense mutation in COQ9 causes autosomal-recessive neonatal-onset primary coenzyme Q10 deficiency: a potentially tretable form of mitochondrial disease. Am J Hum Genet 2009;84:558-66.
- Salviati L, Sacconi S, Murer K, Zacchello G, Franceschini L, Laverda AM, et al. Infantile encephalomyopathy and nephropathy with CoQ10 deficiency: a CoQ10 resposive condition. Neurology 2005;65(4):606-8.
- Rötig A, Appelkdvist EL, Geromel V, Chretien D, Kadhom N, Edery P, et al. Quinone-responsive multiple respiratory-chain dysfunction due to widespread coenzyme Q10 deficiency. Lancet 2000;356:391-5.
- Montini G, Malaventura C, Salviati L. Early coenzyme Q10 supplementation in primary coenzyme Q10 deficiency. N Engl J Med 2008;358(26):2849-50.
- 53. Rivera H, Marín-Hernández E, Delmiro A, García-Silva MT, Quijada-Fraile P, Muley R, et al. A new mutation in the gene encoding mitchondrial seryl-tRNA synthetase as a cause of HUPRA syndrome. BMC Nephrol 2013;14:195.
- 54. De Lonlay P, Valnot I, Barrientos I, Gorbatyuk M, Tzagoloff A, Taanman JW, et al. A mutant mitochondrial respiratory chain assembly protein causes complex III deficiency in patients with tubulopathy, encephalopathy and liver failure. Nat Genet 2001;29:57-60.