letters to the editor

María Sánchez¹, Ricardo Enríquez¹, Ana E. Sirvent¹, Laura Heredia², Isabel Millán¹, Francisco Amorós¹

 ¹ Servicio de Nefrología. Hospital General Universitario de Elche. Alicante. (Spain).
² Servicio de Anatomía Patológica. Hospital General Universitario de Elche. Alicante. (Spain).

Correspondence: María Sánchez

Servicio de Nefrología. Hospital General Universitario de Elche, Camino de la Almazara, s/n. 03203 Elche, Alicante. (Spain).

mariasanchezalcala@yahoo.es nefro elx@gva.es

Novel NPHS1 Gene Mutation in an Iranian Patient with Congenital Nephrotic Syndrome of the Finnish Type

Nefrologia 2013;33(5):747-9 doi:10.3265/Nefrologia.pre2013.Jun.11838

Dear Editor,

Congenital nephrotic syndrome of the Finnish type (CNF; OMIM#256300) is a rare autosomal recessive genetic kidney disease that develops in utero and is usually diagnosed before the age of 3 months of postnatal life.1-3 This disease is defined by massive proteinuria, consecutive hypoproteinemic edema and dyslipidemia from birth. Renal protein loss is furthermore accompanied by hypogammaglobulinemia predisposing these infants to bacterial infections such as peritonitis and respiratory infections, as well as thromboembolic complications that have repeatedly been observed.2,4 Kidney histology in this condition shows progressive mesangial sclerosis and capillary obliteration, and tubulointerstitial fibrosis. Many affected infants are prematurely, have low birth weight, and show poor statural growth and nutritional status.4

The gene that is causative for this condition, *NPHS1* (OMIM*602716),

encodes a trans-membrane cellular adhesion molecule named nephrin which is a crucial component of the glomerular slit diaphragm to maintain the sizeselective filtration barrier.^{1,4}

CNF is a progressive kidney disease and typically leads to end stage renal disease (ESRD) between 3 to 8 years of age. Renal transplants have a considerable risk of recurrence of the glomerular disease due to anti-nephrin antibodies observed in most of affected patients.^{3,4}

Herein, an Iranian boy with CNF is presented who carries a novel mutation in the *NPHS1* gene.

A 45-day-old infant was admitted to the Children' Medical Center Hospital, the Pediatrics Center of Excellence in Iran, with chief complaint of generalized edema. There was a family history of edema and proteinuria in his sibling who died in 2nd month of life without a clear diagnosis. Parents are first cousins consanguine.

At physical examination, the patient had a weight of 4,750g, a body length of 52cm, and his blood pressure was 80/60mmHg. Laboratory data showed blood urea nitrogen (BUN) of 7mg/dL, creatinine (Cr) of 0.39mg/dL, total protein of 5g/dL, and albumin of 2.36g/dL. Other laboratory tests revealed the following values: cholesterol: 152mg/dL, triglyceridemia: 111 mg/dL, calcium: 7.5mg/dL, P: 5.6mg/dL, alkaline phosphatase: 2600IU/L, random protein/Cr: 525/44 mg/mg and 3+ protein in urinalysis. TORCH study was negative and immunologic investigations were normal. Thyroid tests showed hypothyroidism (TSH: 38 ng/dL, FT4: 0.4 ng/L). By echocardiography, valvular pulmonary stenosis was seen. Kidney biopsy showed mesengial proliferation in glomeruli and proliferative changes in smooth muscle layer in the artery, suggestive for nephrotic syndrome (Figure 1). Therefore albumin infusions, levothyroxin, and enalapril (0.1mg/kg/d) and other supportive care were started for the patient.

He developed end-stage renal failure at the age of 6 years and received a renal allograft from an unrelated living donor. Four years later, he was hospitalized again with an abdominal mass. Burkitt's lymphoma was diagnosed and he was put on chemotherapy. However, unfortunately, he died because of cancer progression 7 months later.

Genetic studies on DNA samples of the patient and his parents were performed to analyze the NPHS1 gene for suspected congenital nephrotic syndrome, Finnish type. Exons and flanking intronic regions of the gene (NPHS1 Exon 1-29, NM_004646) were amplified by PCR. PCR amplicons were purified and subjected to direct sequencing using an automated capillary sequencer. Sequences were compared to the reference sequences deposited in the public database (NCBI). In the patient, homozygosity for a 1 bp duplication near the splice acceptor site of exon 17 of the NPHS1 gene was detected (intron c.2213-2dupA homozygous 16: mutation). In both parents the heterozygous carrier status for the

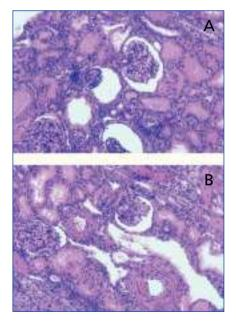

Figure 1. Histopathological findings in renal biopsy.

A. Mesengial proliferation in immature (fetal type) glomeruli with crowded podocytes (Hematoxilin and eosin, 200X). B. Mesengial proliferation in glomeruli and proliferative changes in smooth muscle layer in the artery causing vascular medial hypertrophy (Hematoxilin and eosin, 200X).

letters to the editor

mutation was confirmed (Figure 2). This variation has not been described as a mutation or polymorphism, so far. It is predicted to abrogate splice acceptor function and lead to abnormal splicing of exon 17, thus indicating that this change is indeed a pathogenic mutation. These findings strongly confirmed the diagnosis of CNF in this patient.

The NPHS1 gene covers 26 kb of genomic sequence, comprises 29 exons, and is located on chromosome 19q13. It encodes nephrin, a single pass transmembrane protein consisting of eight extracellular immunoglobulin-like modules, a fibronectin type III-like motif and a cytosolic C-terminal tail. Nephrin represents an important structural and signaling protein in podocytes, that regulate ultrafiltration of proteins at the slit diaphragm and connects foot processes in a zipper-like fashion.⁵⁻⁸

Mutations in this gene cause an autosomal recessively inherited congenital nephrotic syndrome which was first diagnosed in Finland where its prevalence is particularly high due to a founder mutation effect.⁷ Detailed studies identified 2 main mutations in Finnish population, Fin major (L41fsX90) and Fin minor (R1109X), both leading to the absence of nephrin at the slit diaphragm structure. To date, many other NPHS1 mutations have been reported in Finnish and non-Finnish populations, including deletions. insertions, nonsense. missense, splice site and promoter mutations.^{5,7,8} We found a novel mutation in the presented case that also developed Burkitt's lymphoma. Although it could be a rather a chance association, it has not been reported in the literature. Further studies on nature of this gene and follow-up of further cases with such mutation are needed to confirm this association.

Typical findings on electron microscopy include effacement of the foot processes of podocytes, villous formation and complete absence of the slit diaphragm.^{5,7} Renal histopathology usually shows mixed glomerular and tubulointerstitial lesions that vary from mesangial hypercellularity to glomerular sclerosis and/or diffuse mesangial sclerosis and progress with age. Affected individu-

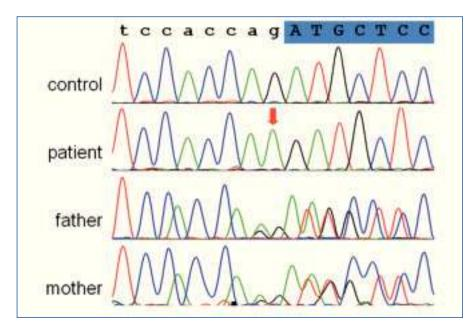

Figure 2. Electropherograms showing the junction region of intron 16 and exon 17 (the shadow, uppercase letters) of the NPHS1 gene. The arrow marks the mutation.

als almost always develop nephrosis soon after birth and may already show prenatal signs of hypoproteniemia such as placental or skin edema.5,7 Fetal proteinuria leads to increase alphafetoprotein concentration in the amniotic fluid and a less important increase of it in maternal plasma, which has been used for prenatal testing especially in high-risk families.49 Affected infants are always resistant to steroids, immunosuppressive drugs and calcineurin inhibitors.^{4,7} These drugs may rather be harmful because of high susceptibility of these patients to infections.4 The disease is rapidly progressive and ESRD usually occur in the first decade of life.

Initial standard treatment for these patients is conservative, including daily or alternating albumin infusions, nutrition with a high-protein, low-salt diet, vitamin, thyroxine substitution and prevention of infection and thrombotic complications.⁴ Most of the patients require bilateral nephrectomy to prevent massive proteinuria before the development of renal failure. Dialysis is recommended until the patient's weight reaches to 8-9kg. The only long term life-saving treatment is renal transplantation.^{5,7}

Conflicts of interest

The authors declare that they have no conflicts of interest related to the contents of this article.

- Schoeb DS, Chernin G, Heeringa SF, Matejas V, Held S, Vega-Warner V, et al. Nineteen novel NPHS1 mutations in a worldwide cohort of patients with congenital nephrotic syndrome (CNS). Nephrol Dial Transplant 2010;25(9):2970-6.
- Kaukinen A, Kuusniemi AM, Helin H, Jalanko H. Changes in glomerular mesangium in kidneys with congenital nephrotic syndrome of the Finnish type. Pediatr Nephrol 2010;25(5):867-75.
- Wu LQ, Hu JJ, Xue JJ, Liang DS. Two novel NPHS1 mutations in a Chinese family with congenital nephrotic syndrome. Genet Mol Res 2011;10(4):2517-22.

letters to the editor

- Niaudet P. Congenital and infantle nephrotic syndrome. Curr Opin Pediatr 2006;16:264-8.
- Khoshnoodi J, Tryggvason K. Congenital nephrotic syndromes. Curr Opin Genet Dev 2001;11:322-7.
- Aya K, Shimizu J, Ohtomo Y, Satomura K, Suzuki H, Yan K, et al. NPHS1 gene mutation in Japanese patients with congenital nephrotic syndrome. Nephrol Dial Transplant 2009;24(8):2411-4.
- Caridi G, Trivelli A, Sanna-Cherchi S, Perfumo F, Ghiggeri GM. Familial forms of nephrotic syndrome. Pediatr Nephrol 2010;25:241-52.
- Hinkes BG, Mucha B, Vlangos CN, Gbadegesin R, Liu J, Hasselbacher K, et al. Nephrotic syndrome in the first year of life: two thirds of cases are caused by mutations in 4 genes (NPHS1, NPHS2, WT1, and LAMB2). Pediatrics 2007;119(4):e907-19.
- Kestila M, Mannikko M, Holmberg C, Gyapay G, Weissenbach J, Savolainen E, et al. Congenital Nephrotic Syndrome of the Finnish Type Maps to the Long Arm of Chromosome 19. Am J Hum Genet 1994;54:757-64.

Sonbol Ameli¹, Martin Zenker², Ameneh Zare-Shahabadi³, Seyed Taher Esfahani¹, Abbas Madani¹, Maryam Monajemzadeh¹, Behnaz Bazargani¹ Nematollah Ataei¹, Niloofar Hajezadeh¹, Nima Rezaei⁴

 ¹ Tehran University of Medical Sciences.
Pediatrics Center of Excellence, Children's Medical Center. Tehran (Iran).
² University Hospital of Magdeburg. Institute of Human Genetics. Magdeburg (Germany).
³ Tehran University of Medical Sciences.
Research Center for Immunodeficiencies, Children's Medical Center. Tehran (Iran).
⁴ Tehran University of Medical Sciences.
Research Center for Immunodeficiencies, Children's Medical Center, and Department of Immunology, School of Medicine. Tehran (Iran).
Correspondence: Sonbol Ameli
Tehran University of Medical Sciences, Pediatrics Center of Excellence,

Children's Medical Center. Dr Qarib St, Keshavarz Blvd, Tehran 14194. sonbol.ameli@gmail.com rezaei_nima@yahoo.com

Stauffer syndrome and prostate carcinoma, two cases in chronic haemodialysis patients

Nefrologia 2013;33(5):749-50 doi:10.3265/Nefrologia.pre2013.May.10953

To the Editor:

Paraneoplastic syndromes (PS) associated with prostate cancer are very uncommon entities, they have different characteristics and are present in the context of advanced neoplasia. Stauffer syndrome (SS) has rarely been described in relation to the latter, and it is mostly described as an initial presentation of neoplasia.¹

We present two clinical cases of patients with prostate cancer on haemodialysis who developed SS.

CASE 1

A 70-year-old male with hypertension and chronic renal failure (CRF) secondnephroangiosclerosis ary to on haemodialysis for three years, diagnosed of Gleason grade 4 hormone refractory prostate adenocarcinoma with bone metastases a year before starting renal replacement therapy. He was treated with goserelin and estramustine due with persistently high prostate-specific antigen (PSA) levels. During hospitalization because of catheter-related bacteriemia due to S. agalactiae, the patient presented with jaundice and pruritus. Laboratory tests showed a cholestatic pattern: bilirubin 29mg/dl of direct dominance, alkaline phosphatase 1713U/l, gamma-glutamyl transpeptidase (GGT) 21U/l, with normal transaminases. C-reactive protein (CRP) and ferritin, after controlling the infectious symptoms, remained elevated. Tumour markers were negative, except for PSA (1548), and viral serologies were negative (hepatitis B virus [HBV], hepatitis C virus [HCV], human immunodeficiency virus). Anti-nuclear, anti-smooth muscle and anti-mitochondrial antibodies were negative. In the computerized tomography (CT)

scan we did not find liver lesions, bile duct dilatation, abdominal lymphadenopathies or lesions consistent with metastases in bone. The symptoms due to which the patient was admitted improved, although he continuously maintained hepatic cholestasis and was discharged. A month later, he developed spontaneous subdural haematoma with secondary seizures; conservative treatment was administered and the patient died.

CASE 2

An 84-year-old male with type 2 diabetes mellitus, monoclonal gammopathy of uncertain significance, CRF of unknown aetiology on haemodialysis for six months. He was diagnosed with prostatic adenocarcinoma with non-assessable Gleason stage (due to prior hormone treatment), with multiple blastic bone metastases two years before starting haemodialysis and was on treatment with leuprolide. He developed progressively of progressive asthenia and malaise. In the laboratory tests, we found a cholestatic pattern with bilirubin of 3.96mg/dl (direct dominance), GGT 490U/l, alkaline phosphatase 581U/l and normal transaminases. He had normal tumour markers, including negative viral serologies (HBV and HCV) and PSA. In the CT scan, we did not observe intrahepatic lesions, bile duct dilatation or abdominal or pelvic adenopathies but we did observe known blastic bone metastasis images. Due to the patient's general and progressive deterioration, we decided not to take more aggressive measures, with exitus also occurring while he was in hospital.

DISCUSSION

SS is a very rare PS, described in relation to malignant tumours (renal carcinoma, lymphoma, chronic lymphocytic leukaemia, medullary thyroid cancer, leiomyosarcoma, prostate cancer, renal sarcoma and malignant schwannoma) or benign lesions (benign haemorrhagic renal cyst, pseudotumoral xanthogranulomatous pyelonephritis).²⁻⁴