letters to the editor

Clin Nephrol 1999;52:253-5.

- Suwabe T, Ubara Y, Tagami T, Sawa N, Hoshino J, Katori H, et al. Membranous glomerulopathy induced by myeloperoxidase-antineutrophil cytoplasmic antibody-related crescentic glomerulonephritis. Intern Med 2005;44:853-8.
- Nasr SH, Said SM, Valeri AM, Stokes MB, Masani NN, D'Agati VD, et al. Membranous glomerulonephritis with ANCA-associated necrotizing and crescentic glomerulonephritis. Clin J Am Soc Nephrol 2009;4:299-308.
- Watanabe S, Arimura Y, Nomura K, Kawashima S, Yoshihara K, Kaname S, et al. A case of MPO-ANCA-associated vasculitis with membranous nephropathy. Nippon Jinzo Gakkai Shi 2011;53:46-52.
- Marshall S, Dressler R, D'Agati V. Membranous lupus nephritis with antineutrophil cytoplasmic antibody-associated segmental necrotizing and crescentic glomerulonephritis. Am J Kidney Dis 1997;29:119-24.
- Meisels IS, Stillman IE, Kuhlik AB. Antiglomerular basement membrane disease and dual positivity for antineutrophil cytoplasmic antibody in a patient with membranous nephropathy. Am J Kidney Dis 1998;32:646-8.
- Klassen J, Elwood C, Grossberg AL, Milgrom F, Montes M, Sepulveda M, et al. Evolution of membranous nephropathy into antiglomerular-basement-membrane glomerulonephritis. N Engl J Med 1974;290:1340-4.
- Yedidag A, Zikos D, Spargo B, MacEntee P, Berkelhammer C. Esophageal carcinoma presenting with nephrotic syndrome: association with anti-neutrophil cytoplasmic antibody. Am J Gastroenterol 1997;92:326-8.
- Chen YX, Yu HJ, Ni LY, Zhang W, Xu YW, Ren H, et al. Propylthiouracil-associated antineutrophil cytoplasmic autoantibody-positive vasculitis: retrospective study of 19 cases. J Rheumatol 2007;34:2451-6.

Guang-Yu Zhou

Department of Nephrology. China-Japan Union Hospital of Jilin University. Changchun, Jilin Province (China). **Correspondence: Guang-Yu Zhou** Department of Nephrology. China-Japan Union Hospital of Jilin University, No.126, Xiantai Street, 130033 Changchun. Jilin Province, China. guangyu&@yahoo.com.cn zhougy@jlu.edu.cn

Pleuroperitoneal communication in peritoneal dialysis patient

Nefrologia 2012;32(4):551-2 doi:10.3265/Nefrologia.pre2012.Jun.11489

To the Editor,

Peritoneal dialysis (PD) is an increasingly frequent therapeutic option for advanced chronic kidney disease. However, this technique is not exempt from complications, the most common being peritonitis. Although you may also observe infections at the exit site of the peritoneal catheter, infection of the subcutaneous tunnel, hernias, abdominal or lumbar pain, haemoperitoneum, chylothorax, pleuroperitoneal communication or hydrothorax, among others.

The infusion of fluid in the peritoneal cavity increases intraabdominal pressure, which may cause the peritoneal fluid to flow into the chest, leading to pleuroperitoneal communication. Cases of pleuroperitoneal communication secondary to peritonitis have also been described.^{1.2.}

We present the case of a 77-year-old male with chronic kidney disease, probably secondary to nephroangiosclerosis, who was on continuous ambulatory PD for 15 days. On the 8th day, the patient had an episode of peritonitis, caused by Streptococcus (viridans group) and was treated according to protocol with ciprofloxacin and vancomycin. The patient went to the emergency department reporting dyspnoea, fever and coughing for 24 hours, along with a deficit of ultrafiltration in recent days.

The examination revealed a general poor health status accompanied by tachypnoea and bilateral hypoventilation, more pronounced in the right pulmonary area.

A chest x-ray showed a moderate right pleural effusion, which was mild on the left side.

Treatment was started with empirical antibiotics for respiratory infection,

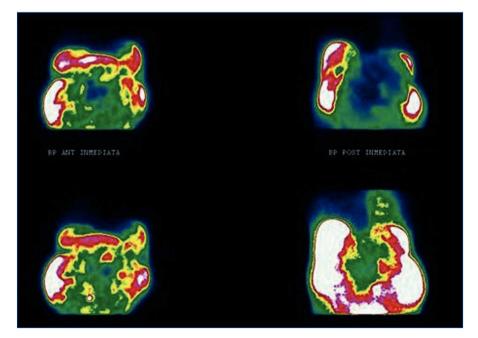

Figure 1. Peritoneal scintigraphy with 99mTc-MAA

Anterior and posterior views in supine position showing the tracer passing to the right hemithorax.

letters to the editor

reducing the febrile syndrome while the dyspnoea continued.

Therapeutic and diagnostic thoracentesis was performed, with transudate characteristics. We found greater glucose in pleural fluid than in plasma. Dyspnoea improved and peritoneal fluid was cultured, showing negative results.

Given the suspicion of pleuroperitoneal communication, an isotopic peritoneogram with 99mTc-MAA was performed. The presence of the radiotracer activity at the right hemithorax suggested the existence of pleuroperitoneal communication in this hemithorax (Figure).

Having confirmed the diagnosis of pleuroperitoneal communication, it was decided to temporarily suspend PD and the patient was transferred to haemodialysis.

DISCUSSION

Patients on PD may present technique-related complications, the most frequent being peritonitis, catheterrelated infections, hernias; and among the less frequent ones is pleuroperitoneal communication.2.3 This occurs by congenital or acquired diaphragmatic defects, due to an increase in intra-abdominal pressure when instilling peritoneal fluid. This can also be associated, in some cases, with peritonitis episodes.1 Its incidence rate ranges between 1.6% and 2%, although it is believed to be greater in some cohorts. It is more frequent in women and on the righthand side. Our patient is a male who presented right pleuroperitoneal communication, and whose diagnosis was reached due to the clinical suspicion in the presence of dyspnoea, hypoventilation, and decreased ultrafiltration.²

Chest x-ray revealed pleural effusion. The thoracentesis showed a liquid with characteristics of fluid transudate, and the concentration of glucose in pleural fluid was greater than in plasma.^{2,3}

The isotopic peritoneogram with 99mTc-MAA, showing pleuroperitoneal communication, was very useful for confirming the diagnosis.⁴

Before diagnosis other causes of dyspnoea should be ruled out, such as salt retention, heart failure, hypoproteinaemia, infections or neoplasias.³

Treatment consists of the final or temporary cessation of PD, with peritoneal rest and transition to haemodialysis. In some cases where the patient maintains residual diuresis, you may continue automated PD (APD) at low volumes or APD at low volumes with dry day. In some occasions, it is necessary to perform pleurodesis, either chemical (tetracycline), surgical or with the patient's blood.⁵

In our case, the decision was peritoneal rest with temporary transition to haemodialysis.

In some cases, treatment does not deliver good results, giving rise to the abandonment of the technique (PD) and the final transition to haemodialysis.

Conflicts of interest

The authors affirm that they have no conflicts of interest related to the contents of this article.

- Mahale AS, Katyal A, Khanna R. Complications of peritoneal dialysis related to increased intra–abdominal pressure. Adv Perit Dial 2003;19:130-5.
- Díaz Mancebo R, del Peso Gilsanz G, Rodríguez M, Fernández B, Ossorio González M, Bajo Rubio MA, et al. Comunicación pleuro-peritoneal en pacientes en diálisis peritoneal. Experiencia en un centro y revisión de la literatura. Nefrologia 2011;31(2):213-7.
- García Méndez I, Ferran Sureda N, Guasch Aragay B. Fuga pleuroperitoneal tardía en paciente en diálisis peritoneal. Nefrologia

2009;29(4):368-369.

- Hernández AC, Martín Ferrer MD, Coronado Poggio M, Escabias del Pozo C, Coya Viña J, Martín Curto L. Gammagrafía peritoneal con 99mTc- MAA en las comunicaciones pleuroperitoneales en pacientes en diálisis peritoneal. Rev Esp Med Nucl 2010;29(2):84-6.
- Chow KM, Szeto CC, Li PK. Management options for hydrothorax complicating peritoneal dialysis. Semin Dial 2003; 16:389-94.

Beatriz García-Maldonado¹, Manuel Guerrero-Ortiz², J. Ramón Gómez-Fuentes², Remedios Garófano-López¹, M. Carmen Prados-Soler¹, M. Dolores del Pino y Pino¹ ¹ Servicio de Nefrología. Complejo Hospitalario Torrecárdenas. Almería. ² Servicio de Medicina Nuclear. Complejo Hospitalario Torrecárdenas. Almería. (Spain). Correspondence: Beatriz García Maldonado Servicio de Nefrología. Complejo Hospitalario Torrecárdenas. Argentina, 5. 04700 Almería. (Spain). bea213@hotmail.com

31 year old woman with Munchausen syndrome in haemodialysis. Case report and literature review Nefrologia 2012;32(4):552-4

doi:10.3265/Nefrologia.pre2012.Mar.11402

To the Editor,

Factitious disorders (FD) and malingering (M) include people who, deliberately, pretend or produce diseases to assume the role of sick, portraying symptoms or signs that may be physical, psychological or both.¹ On FD there is no demonstrable external incentive and this practice is more predominant in women. Malingering patients look for a secondary gain and it