#### Letter to the Editor

## First bacteremia outbreak due Achromobacter spp. in hemodialysis patients in Mexico $^{*}$

## Primer brote de bacteriemia por Achromobacter spp. en pacientes de hemodiálisis en México

#### Dear Editor,

Nosocomial infections are potentially preventable conditions, with a high socioeconomic cost.<sup>1</sup> Vascular access for haemodialysis is constantly subjected to manipulation by health personnel, so in these patients the risk of bloodstream infections increases considerably.<sup>2</sup>

Achromobacter is a non-fermentative, gram-negative aerobic bacillus of the *Burkholderiales* order, widely distributed in nature.<sup>3</sup> It has been obtained from various types of environmental samples from surfaces in hospital units.<sup>4</sup> In the context of haemodialysis patients, few cases of infection by this microorganism have been described.<sup>5,6</sup> It has been identified in outbreaks in other patient cohorts, and is often associated with medical care or the use of antiseptic solutions.<sup>7–10</sup> To date, there have been no epidemic outbreaks associated with this bacterium in any type of patient in Mexico.

We present an outbreak of bacteraemia caused by two species of Achromobacter in haemodialysis patients at a hospital in Guadalajara, Mexico. The objective was to identify the source of infection to establish measures for its control and to characterise the clinical characteristics of these cases.

The outbreak study was developed between April and July 2019, and all patients assigned to the Haemodialysis Unit (HU) of the hospital were included. Suspected cases were patients who received haemodialysis sessions in the HU during that period and who had a fever or chills after a session. A blood sample was taken from all of them for blood culture.

To identify the source of contagion among the patients, samples were collected from surfaces with potential risk of contamination: sinks, haemodialysis machines and chairs, and antiseptic solutions from the catheter insertion site.

Of the 207 patients assigned to the HU, 34 (16%) presented with symptoms compatible with bacteraemia. In 17 of these patients, the diagnosis of Achromobacter bacteraemia was confirmed, in 10 cases (59%) Achromobacter xylosoxidans was isolated, and in seven (41%) Achromobacter denitrificans was isolated.

All confirmed cases presented chills during the sessions, but in the telephone interview they reported having presented other signs and symptoms. These included fever in six of the cases (35%), tachycardia in 12 (71%), hypotension in four (24%), and tachypnoea in one (6%).

### Table 1 – Main clinical and biochemical characteristics of the cases of bacteraemia due to Achromobacter spp.

the cases of bacteracinia due to remonobacter spp.	
Variable	Cases of bacteraemia due to Achromobacter spp.
Ν	17
Gender, male/female	8/9
Age in years (mean $\pm$ SD)	$52\pm18$
Vascular access, temporary catheter/arteriovenous fistula	17/0
Months since the placement of the vascular access	31±33
Temporary catheter for more than 6 months (%)	16 (94)
Diabetes mellitus (%)	9 (53)
Haemoglobin, g/dl (mean $\pm$ SD)	9±2
Leukocytes, 10 $^3$ /l (mean $\pm$ SD)	7±3
Leukocytosis (%)	3 (18)
Leukopenia (%)	3 (18)
Platelets, 10 $^3$ /l (mean $\pm$ SD)	$203\pm74$
Lymphocytes, $10^4/\mu l$ (mean $\pm$ SD)	$1 \pm 0.6$
Monocytes, $10^4/\mu l$ (mean $\pm$ SD)	$0.5\pm0.2$
Eosinophils, 10 $^4/\mu l$ (mean $\pm$ SD)	$0.2 \pm 0.2$
Neutrophils, 10 $^4/\mu l$ (mean $\pm$ SD)	$5\pm0.3$
Creatinine, mg/dl (mean $\pm$ SD)	9±4
Glucose, mg/dl (mean $\pm$ SD)	$102\pm65.6$
Urea, mg/dl (mean $\pm$ SD)	$96\pm50.8$
SD: standard deviation.	

DOI of original article:

https://doi.org/10.1016/j.nefro.2020.09.001.

<sup>\*</sup> Please cite this article as: Vázquez Castellanos JL, Copado Villagrana ED, Torres Mendoza BMG, Gallegos Durazo DL, González Plascencia J, Mejía-Zárate AK. Primer brote de bacteriemia por Achromobacter spp. en pacientes de hemodiálisis en México. Nefrologia. 2022;42:101–103.

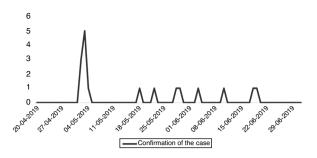

Figure 1 – Epidemic curve graph of cases, according to the date confirmed.

It should be noted that all the cases had a temporary catheter for haemodialysis, and 16 of them (94%) had it for more than six months. The main clinical and demographic characteristics are shown in Table 1.

On 5 May, the HU reported to the Epidemiological Surveillance Unit (USE) the presence of several apparently associated cases of bacteraemia. The microbiology laboratory (ML) reported the presence of a previously unreported microorganism on the same day. On 15 May, the USE integrated this information and declared the presence of the outbreak in the HU with nine confirmed cases, for which vigilance of hand hygiene measures was intensified and exhaustive cleaning routines were carried out to contain the outbreak without suspending activities. Fig. 1 shows the epidemic curve, according to the date of confirmation of the cases.

The results of the environmental bacteriological sampling reported the presence of Achromobacter *xylosoxidans* and *Achromobacter denitrificans* in the benzalkonium chloride disinfectant solution used, obtained from the bottles used in the haemodialysis area, and in unopened containers from one of the product batches that were found in the unit's warehouse, and the suspension of its use was ordered. In the cultures of the surface samples and other solutions, no growth of any organisms was observed.

The confirmed cases were exclusively concentrated in the haemodialysis area, because the disinfectant solution was used only in this service.

After the withdrawal of the disinfectant solution from the hospital, there were no more cases. The last case was identified on 18 June and the incident was deemed ended on 1 July.

In all cases, the infection was resolved. However, nine patients (53%) were hospitalised to continue with the bacteraemia study protocol, and in three of them the catheter was removed and repositioned the same day. All patients survived the infection and continued with renal replacement therapy without complications.

It was concluded that the benzalkonium chloride solution, contaminated at origin, was responsible for the outbreak. In 2015, this solution from the same brand was associated with an outbreak of *Serratia marcescens* in another HU of a hospital in the same city.

#### **Conflicts of interest**

The authors declare that they have no conflicts of interest.

#### REFERENCES

- Ferrer C, Almirante B. Infecciones relacionadas con el uso de los catéteres vasculares. Enferm Infecc Microbiol Clin. 2014;32:115–24, http://dx.doi.org/10.1016/j.eimc.2013.12.002.
- Lok CE, Foley R. Vascular Access morbidity and mortality: Trends of the last decade. Clin J Am Soc Nephrol. 2013;8:1213–9, http://dx.doi.org/10.2215/CJN.01690213.
- Parkins MD, Floto FA. Emerging bacterial pathogens and changing concepts of bacterial pathogenesis in cystic fibrosis. J Cystic Fibros. 2015;14:293–304, http://dx.doi.org/10.1016/j.jcf.2015.03.012.
- Amoureux L, Bador J, Fardeheb S, Mabille C, Couchot C, Massip C, et al. Detection of Achromobacter xylosoxidans in Hospital, Domestic, and Outdoor Environmental Samples and Comparison with Human Clinical Isolates. Appl Environ Microbiol. 2013;79:7142–9, http://dx.doi.org/10.1128/AEM.02293-13.
- Tena D, Carranza R, Barberá JR, Valdezate S, Garrancho JM, Arranz M, et al. Outbreak of long-term intravascular catheter-related bacteremia due to Achromobacter xylosoxidans subspecies xylosoxidans in a hemodialysis unit. Eur J Clin Microbiol Infect Dis. 2005;24:727–32, http://dx.doi.org/10.1007/s10096-005-0028-4.
- Justo-Avila P, Fernandez-Antuña L, Compte-Jove MT, Gallego-Gil C. Achromobacter xylosoxidans en dos pacientes en hemodiálisis. Nefrología. 2014;34:13–4, http://dx.doi.org/10.3265/Nefrologia.pre2014.May.12141.
- Hugon E, Marchandin H, Poirée M, Fosse T, Sirvent N. Onco-Haematology Department Related to Strain With High Surviving Ability in Contaminated Disinfectant Atomizers. J Hosp Infect. 2015;89:116–22, http://dx.doi.org/10.1016/j.jhin.2014.07.012.
- Turel O, Kavuncuoglu S, Hosaf E, Ozbek S, Aldemir E, Uygur T, et al. Bacteremia Due to Achromobacter Xylosoxidans in Neonates: Clinical Features and Outcome. Braz J Infect Dis. 2013;17:450–4, http://dx.doi.org/10.1016/j.bjid.2013.01.008.
- Molina-Cabrillana J, Santana-Reyes C, González-García A, Bordes-Benítez A, Horcajada I. Outbreak of Achromobacter Xylosoxidans Pseudobacteremia in a Neonatal Care Unit Related to Contaminated Chlorhexidine Solution. Eur J Clin Microbiol Infect Dis. 2007 26 435-437, http://dx.doi.org/10.1007/s10096-007-0311-7.
- Reverdy ME, Freney J, Fleurette J, Coulet M, Surgot M, Marmet D, et al. Nosocomial Colonization and Infection by Achromobacter Xylosoxidans. J Clin Microbiol. 1984;19:140–3.

José Luis Vázquez Castellanos<sup>a</sup>,

Edgar Daniel Copado Villagrana<sup>b,\*</sup>,

Blanca Miriam Guadalupe Torres Mendoza<sup>c</sup>,

Diana Lizeth Gallegos Durazo<sup>b</sup>, Juana González Plascencia<sup>a</sup>, Adriana Karina Mejía-Zárate<sup>a</sup>

<sup>a</sup> Hospital General Regional Núm. 110, Instituto Mexicano del Seguro Social, Guadalajara, Jalisco, Mexico

<sup>b</sup> Unidad de Medicina Familiar Núm. 53, Instituto Mexicano del Seguro Social, Zapopan, Jalisco, Mexico

Funding

<sup>c</sup> Centro de Investigación Biomédica de Occidente, Instituto Mexicano del Seguro Social, Guadalajara, Jalisco, Mexico

\* Corresponding author.

E-mail address: edcovi92@gmail.com (E.D. Copado Villagrana).

2013-2514/© 2022 Published by Elsevier España, S.L.U. on behalf of Sociedad Española de Nefrología. This is an open access article under the CC BY-NC-ND license (http:// creativecommons.org/licenses/by-nc-nd/4.0/). https://doi.org/10.1016/j.nefroe.2022.03.003

#### Letter to the Editor

# C3 glomerulopathy associated to B-cell chronic lymphocytic leukemia

### Glomerulopatía C3 asociada a leucemia linfocítica crónica de células B

Dear Editor,

B-cell chronic lymphocytic leukemia (CLL-B) is the most commonly diagnosed leukemia in adults in Europe.<sup>1</sup>

Kidney involvement has been described at diagnosis with an incidence of  $7.5\%^{2,3}$  and 16.2% during the course of the disease.<sup>4</sup> C3 glomerulonephritis (C3GN) is a rare disease characterized by accumulation of complement factors in the glomeruli due to overactivation and abnormal regulation of the alternative pathway of complement. One of the abnormalities commonly associated with this entity is the detection of a monoclonal gammopathy, being CLL one of the hematological diseases less commonly associated with C3GN.<sup>5</sup>

We present a case of a 68-year-old woman with overweight, hypertension and diabetes mellitus. She had non-proliferative diabetic retinopathy and hypertensive heart disease. Six months before she had the diagnosis of CLL-B with no clinical or laboratory criteria for targeted treatment. She presented with uncontrolled hypertension, anasarca and respiratory acidemia due to type 2 respiratory insufficiency, progressing rapidly to respiratory failure and mechanical ventilation. Biochemical investigation showed worsening anemia and leukocyte count, acute renal injury, hyperkalemia, hyperuricemia and hypoalbuminemia. The urine sediment had leukocyturia, erythrocyturia and hyaline and granulous casts and 24-h urine protein was 5.6 g. A renal ultrasound only showed discrete loss of cortical-medullary transition.

Pleural involvement by CLL was excluded. Serology studies for hepatitis B, C, VDRL and HIV 1 and 2 were negative. Immunologic studies showed decreased complement C3 levels with normal levels of C4. Anti-Neutrophilic Cytoplasmic Autoantibody (ANCA) were negative, cryoglobulins and anti-PLA2R (ELISA) were normal. Electroimmunosubtraction showed two bands with monoclonal characteristics (serum IgM/Lambda and IgG/Kappa and urinary IgG/Lambda type and free lambda light chains).

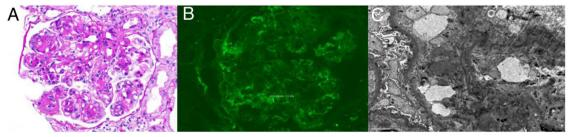

Fig. 1 – (A) Glomerulus showing moderate mesangial widening and thickening of capillary walls, as well as double contours. (Periodic acid-Schiff stain (PAS) stain, 200×), (B) Immunofluorescence microscopy showing small granular deposits of complement (C3), mainly in the glomerula mesangium (×200). (C) Electron microscopy revealing electron dense deposits in the mesangial matrix (×8000).