

REFERENCES

- Hernández D, Moreso F. ¿Ha mejorado la supervivencia del paciente tras el trasplante renal en la era de la moderna inmunosupresión? *Nefrología*. 2013;33:171-80.
- Adler E, Goldfinger J, Kalman J, ParK M, Meier D. Palliative Care in the treatment of advanced heart failure. *Circulation*. 2009;120:2597-606.
- Zacharias H, Raw J, Nunn A, Parson S, Johnson M. Is there a role for subcutaneous furosemide in the community and hospice management of end-stage heart failure? *Palliat Med*. 2011;25:658-63.
- Zatarain-Nicolás E, López-Díaz J, de la Fuente-Galán L, García-Pardo H, Recio-Platero A, San Román-Calvar JA. Tratamiento de la insuficiencia cardíaca descompensada con furosemida subcutánea mediante bombas elastoméricas: experiencia inicial. *Rev Esp Cardiol*. 2013;66:1002-4.
- Moreno Conde M, López Ibáñez Z, Santos Moyano E, Ramiro Ortega J, Bonilla Palomas A, Gámez López B, et al. Infusión continua de furosemida subcutánea mediante bomba elastomérica como tratamiento domiciliario paliativo en pacientes con insuficiencia cardíaca terminal: experiencia inicial. *Rev Clin Esp*. 2015;215(Espec Congr):863.
- Ojeifo O, Russell S, Okwuosa I, Almansa J, Cuomo K, Cummings A. Subcutaneous versus intravenous furosemida in the Johns Hopkins Heart Failure Bridge Clinic. *J Card Fail*. 2016;22:S81.
- Vázquez A, Hernández C, Rivera MG, Maestro FJ. El uso de la vía subcutánea en la práctica clínica de la Atención Primaria. *Cad Aten Primaria*. 2010;17:108-11.

Montserrat Picazo Sánchez^{a,*}, Marlen N. Castillo Lorenzo^b, Marc Cuxart Pérez^a, Ramon Sans Lorman^a

^a Servicio de Nefrología, Fundació Salut Empordà, Figueres, Gerona, Spain

^b Centro Sociosanitario Bernat Jaume, Fundació Salut Empordà, Figueres, Gerona, Spain

* Corresponding author.

E-mail address: mps4827@yahoo.es (M. Picazo Sánchez).

2013-2514/© 2017 Sociedad Española de Nefrología. Published by Elsevier España, S.L.U. This is an open access article under the CC BY-NC-ND license (<http://creativecommons.org/licenses/by-nc-nd/4.0/>).

<https://doi.org/10.1016/j.nefro.2017.11.020>

Waldenström macroglobulinemia presenting as cryoglobulinemic type II membranoproliferative glomerulonephritis[☆]

Macroglobulinemia de Waldenström presentándose como glomerulonefritis membranoproliferativa crioglobulinémica tipo II

Dear Editor,

Waldenström macroglobulinemia (MW) is a low-grade malignant lymphoproliferative disorder, with well recognized manifestations such as kidney disease and type I cryoglobulinemia; however, cryoglobulinemic membranoproliferative glomerulonephritis (GNMP) has been describe in only few isolated cases.^{1,2}

Here, we present the case of a patient with cryoglobulinemic glomerulonephritis associated with Waldenström's disease.

A 68-year-old woman consulted for new-onset oedemas, arthralgias and purpuric lesions in lower limbs. She had medical history of hypertension, dyslipidemia, monoclonal gammopathy of unknown significance, kappa IgM diagnosed in 2012, followed up by hematology department that did not

require specific treatment and inactive infection of hepatitis B virus (HBV) without requiring treatment.

Physical examination revealed edemas with fovea and purpuric lesions on both legs (Fig. 1). Blood test showed, VSG: 82 mm; creatinine: 1.2 mg/dl; glomerular filtration rate: 55 ml/min; LDH 604 UI/l; proteins: 5.7 g/dl; albumin: 3.0 g/dl; proteinuria 3.7 g/day; hypogammaglobulinemia IgG and IgM; reduced complement, C3: 1.4 mg/dl and C4: 0.06 mg/dl.

The serologies of HIV, HCV, HBVsAg, anti-HBV, HBeAg were negative and anti-HBV positive, with a viral load of HBV-DNA 87 and a normal level of transaminases, being labeled as an inactive carrier of HBV without abnormality in the liver function.

The immune study showed mixed monoclonal cryoglobulinemia IgM kappa with cryocrit of 7%. The serum immunofixation revealed a kappa IgM band, with quantification

DOI of original article:

<https://doi.org/10.1016/j.nefro.2017.09.006>.

[☆] Please cite this article as: Antón Vázquez V, Giménez Torrecilla I, Gomà Gallego M, Paredes Henao V. Macroglobulinemia de Waldenström presentándose como glomerulonefritis membranoproliferativa crioglobulinémica tipo II. *Nefrología*. 2018;38:439-441.



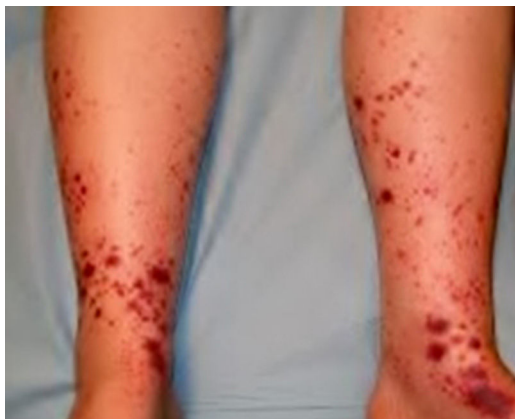

Fig. 1 – Palpable purpura in lower extremities.

of the homogeneous component of 2.8 g/L. The proteins in urine showed an electrophoretic image of glomerular type. Anti-nuclear, anti-DNA, anti-ENA, anti-glomerular basement membrane antibodies and ANCA were negative.

A thoracic and abdominal CT was performed, without evidence of adenopathies suggestive of a lymphoproliferative process. The bone marrow aspirate reported the presence of kappa monoclonal lymphocytosis B, CD5 negative, CD23 weak, CD10 negative, compatible with Waldenström macroglobulinemia.

A renal biopsy was performed, the sample contained a total of 34 glomeruli, showing a lobulated appearance with marked endocapillary hypercellularity, with doubling of basement membranes and with subendothelial fuchsin

deposits. Direct immunofluorescence was diffusely positive and globally for IgM, C3 and kappa, with a pattern of membranoproliferative glomerulonephritis. The histology described was compatible with cryoglobulinemic glomerulonephritis (Fig. 2).

These results allowed us to establish the diagnosis of cryoglobulinemic MPGN associated with low-risk MW, suggesting active treatment for the associated renal involvement. Treatment with rituximab was agreed, after joint multidisciplinary evaluation. Previously, treatment of chemoprophylaxis with isoniazid due to latent tuberculosis and treatment of HBV carrier status with tenofovir was established.

The patient was started on rituximab, with progressive decrease of proteinuria, remission of edema, polyarthralgia and disappearance of skin purpura, after the 2nd dose of the drug. After 4 months, the patient remained asymptomatic and with a proteinuria of 0.4 g/day.

Waldenström's disease is a malignant lymphoproliferative disorder characterized by bone marrow infiltration and monoclonal production of IgM B lymphocytes. In recent years, several authors have associated the presence of monoclonal processes with the histological pattern of MPGN. One study observed that the most frequent hematological disorder associated to MPGN was monoclonal gammopathy of uncertain significance, followed by: B cell lymphoma, Waldenström macroglobulinemia, chronic lymphatic leukemia and multiple myeloma.³

With the appearance of increasing number of cases, it is postulated that dysproteinemias could act as a mechanism that triggers the deregulation of the alternative pathway of complement.⁴ However, cryoglobulinemic glomerulonephritis, sometimes described in type II cryoglobulinemia,

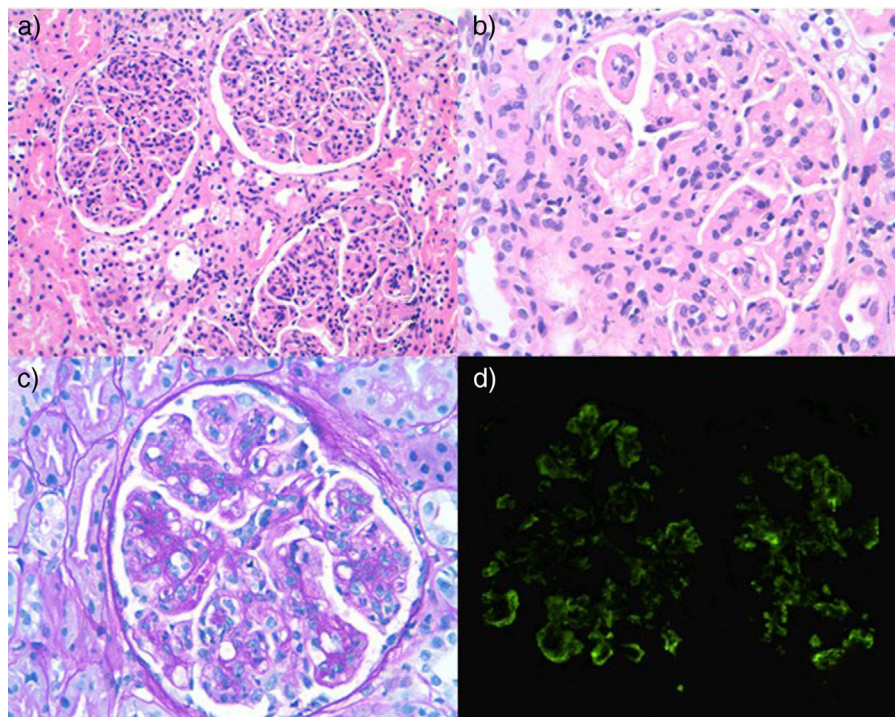

Fig. 2 – (a) Lobulated glomeruli with marked diffuse endocapillary hypercellularity. (b) Marked endocapillary hypercellularity, occasional subendothelial fuchsin deposit and apparent thickening of basement membrane. (c) Occasional double contour. (d) Positive direct immunofluorescence with parietal pattern.

consisting of polyclonal IgG and monoclonal IgM, associated with Waldenström macroglobulinemia is a rare finding in the literature.^{5–7}

The MW is a disease characterized by a relatively indolent course. However, in some patients the disease is more aggressive and it is associated with a worse prognosis. The indications for early treatment are mainly the presence of severe cytopenia, organomegaly or “bulky” adenopathy, symptomatic hyperviscosity, cryoglobulinemia, severe neuropathy, amyloidosis, cryoglobulin disease or progression of the disease. Recent studies recommend the combination of rituximab with analogs and/or alkylating agents or cyclophosphamide.⁸

The treatment of secondary mixed cryoglobulinemia will depend on the treatment of the disease to which it is associated. The use of rituximab seems to be a safe and effective therapeutic option, without forgetting the importance of concomitant treatment with antiviral HBV therapy, given the risk of reactivation of the infection during the course of rituximab therapy.^{9,10}

This case illustrates the usefulness of renal biopsy in the diagnosis of certain hematological dysproteinemias such as Waldenström’s macroglobulinemia, which can be expressed early at the glomerular level, being essential for adequate therapeutic management. The cryoglobulinemic membranoproliferative glomerulonephritis associated with MW is described as very infrequent renal manifestation.

REFERENCES

1. Audard V, Georges B, Vanhille P, Toly C. Renal lesions associated with IgM-secreting monoclonal proliferations: revisiting the disease spectrum. *Clin J Am Soc Nephrol.* 2008;3:1339–49.
2. Cho S, Chang SE, Kim KR. Waldenström’s macroglobulinaemia presenting as reticulate purpura and bullae in a patient with hepatitis B virus infection. *Clin Exp Dermatol.* 2001;26:513–7.
3. Ott G, Balague-Ponz O, de Leval L, de Jong D. Commentary on the WHO classification of tumors of lymphoid tissues 2008: indolent B cell lymphomas. *J Hematop.* 2009;2:77–81.
4. Sethi S, Zand L, Leung N, Smith RJ, Jevremonic D, Herrmann SS, et al. Membranoproliferative glomerulonephritis secondary to monoclonal gammopathy. *Clin J Am Soc Nephrol.* 2010;5:770–82.
5. Kim YL, Gong SJ, Hwang YH, Joo JE, Cho YU, Lee JA, et al. Waldenström macroglobulinemia with CD5+ expression presented as cryoglobulinemic glomerulonephropathy: a case report. *J Korean Med Sci.* 2011;26:824–8.
6. Kratochvil D, Amann K, Bruck H, Büttner M. Membranoproliferative glomerulonephritis complicating Waldenström’s macroglobulinemia. *BMC Nephrol.* 2012;13:172.
7. Matignon M, Cacoub P, Colombat M, Saadoun D, Brocheriou I, Mougenot B, et al. Clinical and morphologic spectrum of renal involvement in patients with mixed cryoglobulinemia without evidence of hepatitis C virus infection. *Medicine (Baltimore).* 2009;88:341–8.
8. Dimopoulos MA, Gertz MA, Kastritis E. Update on treatment recommendations from the fourth international workshop on Waldenström’s macroglobulinemia. *J Clin Oncol.* 2009;27:120–6.
9. Hanbali A, Khaled Y. Incidence of hepatitis B reactivation following rituximab therapy. *Am J Hematol.* 2009;84:195.
10. Pasquet F, Combarrous F, Macgregor B, Coppere B, Mausservey C, Ninet J. Safety and efficacy of rituximab treatment for vasculitis in hepatitis B virus-associated type II cryoglobulinemia: a case report. *J Med Case Rep.* 2012; 6:39.

Vanesa Antón-Vázquez^{a,*}, Isabel Giménez Torrecilla^b,
Montserrat Gomà Gallego^c, Viviana Paredes Henao^d

^a St George’s University of London, UK

^b Servicio de Nefrología, Hospital Moisès Broggi, Sant Joan Despí, Barcelona, Spain

^c Servicio de Anatomía Patológica, Hospital Universitari de Bellvitge, Hospitalet de Llobregat, Barcelona, Spain

^d Servicio de Hematología, Hospital Moisès Broggi, ICO, Sant Joan Despí, Barcelona, Spain

* Corresponding author.

E-mail address: vanesa.anton.v@gmail.com
(V. Antón-Vázquez).

2013-2514/© 2018 Published by Elsevier España, S.L.U. on behalf of Sociedad Española de Nefrología. This is an open access article under the CC BY-NC-ND license (<http://creativecommons.org/licenses/by-nc-nd/4.0/>).
<https://doi.org/10.1016/j.nefro.2018.03.006>