

Revisiting Schnitzler syndrome: A rare severe form of acute kidney injury and monoclonal gammopathy

Revisitando el síndrome de Schnitzler: una forma severa rara de lesión renal aguda y gammopatía monoclonal

Dear Editor,

Schnitzler syndrome is a rare acquired autoinflammatory disease, consisting of urticarial exanthema and monoclonal gammopathy, often associated with systemic symptoms, but only rarely with kidney involvement.¹ The diagnosis relies on clinical, laboratory and radiological findings, as well as exclusion of other diseases. The Strasbourg criteria are used to establish a definitive diagnosis.² Although there is no currently approved treatment for Schnitzler syndrome, the use of interleukin-1 (IL-1) signaling pathway antagonists has changed the prognosis of the disease.

We describe a case of a 69-year-old woman with a past medical history of rheumatic mitral valve stenosis, tuberculous lymphadenitis, arterial hypertension, and a normal kidney function. The patient first required medical attention for non-pruritic rash and arthralgias, treated successfully with steroids and an anti-histaminic. Ten days after this first episode, she was admitted to the emergency room for recurrence of those complaints, along with oliguria. Laboratory tests confirmed acute kidney injury (serum creatinine [sCr] 4.4 mg/dL) with hypocomplementemia (low C3 and C4) for which no etiology was found. At the time antinuclear antibody, anti-double stranded DNA antibody, anti-neutrophil cytoplasmic antibodies, and cryoglobulins were negative, with normal C1q levels. Symptoms resolved after one week with corticosteroids, and she was discharged with normal kidney function and complement levels. One week later, the patient had a similar episode, complicated with acute pulmonary edema refractory to medical therapy, prompting the need for hemodialysis, and further transference to our unit. Laboratory results were positive for normocytic anemia, mild leukocytosis (without eosinophilia), elevated C-reactive protein (CRP), low C3 (0.5 g/L) and C4 (<0.02 g/L), and a monoclonal IgG-kappa gammopathy. Immune laboratory tests were repeated, and were all negative. Blood cultures were persistently negative. Urinalysis revealed non-nephrotic proteinuria without hematuria, and kidney ultrasound showed normal kidneys. The kidney biopsy revealed a membranoproliferative glomerulonephritis with monoclonal IgG kappa deposits (Fig. 1), without amyloid deposits. The skin biopsy demonstrated a lymphocytic infiltrate compatible with urticaria, without evidence of vasculitis; bone marrow aspirate and biopsy were nonspecific, ruling out lymphoproliferative disease

(<5% plasmacytes). A bone scintigraphy was also performed, showing hyperfixation in the large joints. The echocardiogram revealed moderate to severe mitral insufficiency, with suspicion of valvular vegetation. However, the diagnosis of infectious endocarditis was excluded after no clinical recovery under prolonged empirical and broad-spectrum antibiotics and subsequent valvular repair surgery confirmed its non-infectious nature. After excluding other causes, the diagnosis of Schnitzler syndrome was considered according to the Strasbourg criteria. Oral prednisolone was started (1 mg/kg/day), with progressive improvement of renal function, allowing hemodialysis suspension. There was also resolution of the remainder complaints. Anti-interleukin-1 antagonist (anakinra) was started on day 53 of admission, and steroids were tapered. The patient was discharged, with a sCr 2.0 mg/dL. Prednisolone was discontinued after 3 months and treatment with anti-interleukin-1 antagonist (100 mg/day) alone has been maintained. Almost two years after the diagnosis, the patient has not experienced any relapses and renal function is normal (sCr 0.98 mg/dL).

This patient was transferred to our unit after 2 episodes of acute kidney injury of unknown cause. The occurrence of recurrent episodes of urticariform exanthema, arthralgias, elevated acute inflammatory parameters, acute kidney injury and hypocomplementemia, raised the possibility of a systemic autoimmune or autoinflammatory disease. However, the first etiologic study was negative. It was the monoclonal gammopathy that clinched the diagnosis, further supported by its favorable response to anakinra. One of the findings that did not support the diagnosis was the lymphocytic infiltrate on the skin biopsy, instead of a neutrophilic one. However, it is compatible with urticaria, and the skin biopsy findings are often heterogeneous, with reported cases of Schnitzler syndrome with mild mononuclear infiltrate.³⁻⁶

Kidney involvement in Schnitzler syndrome is rare and, to the best of our knowledge, there are only three cases reported (Table 1).

Monoclonal gammopathies are frequently associated with kidney disease, usually dependent on the physicochemical properties of monoclonal Ig. However, even in the absence of a full-blown lymphoproliferative disorder, end organ damage can still occur, and prompt treatment is advised. Monoclonal gammopathy of renal significance (MGRS) was introduced to distinguish it from monoclonal gammopathy of undetermined

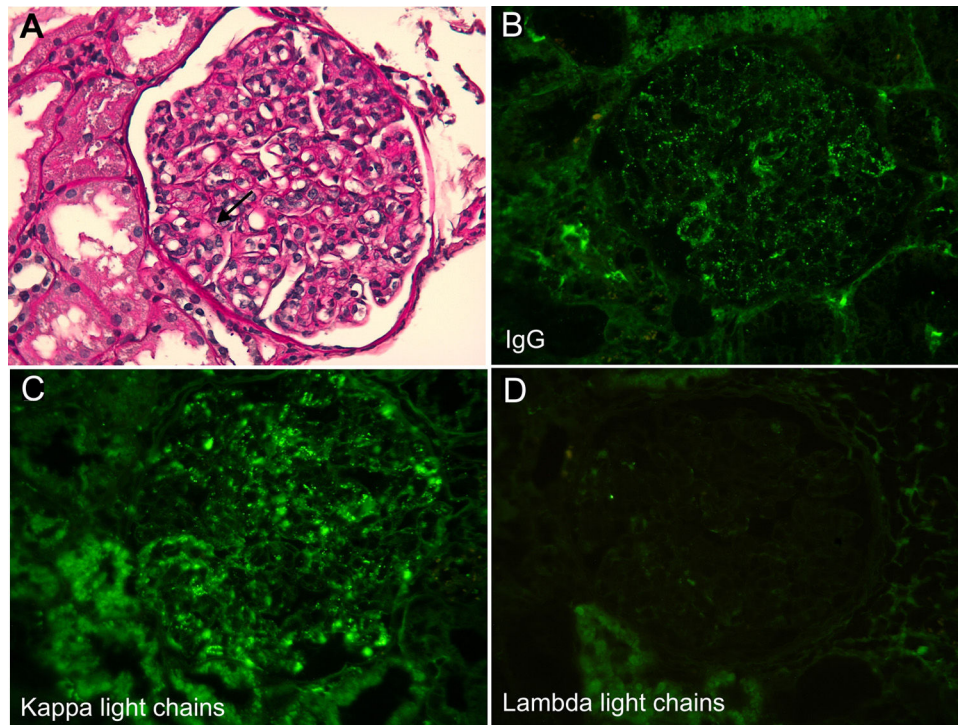

Fig. 1 – Kidney biopsy. (A) Light microscopy (periodic acid–Schiff stain, 400×), with glomerulus showing endocapillary proliferation and double-contour formation along the capillary walls (arrow). (B) Immunofluorescence with deposits of immunoglobulin (IgG). (C) Immunofluorescence with deposits of kappa light chains. (D) Immunofluorescence with no deposits of lambda light chains.

Table 1 – Reported cases of Schnitzler syndrome with renal involvement.

Author	Maximum sCr (mg/dL)	Monoclonal protein type	Histology	Treatment
Westhoff et al. (2006)	1.6	IgM	Kidney biopsy not performed	Antihistamines Corticosteroids Azathioprine Colchicine Trofosfamide Mycophenolate mofetil Interferon α -2a Plasmapheresis Rituximab
Iwafuchi et al. (2012)	1.0	IgM- κ	Membranous nephropathy	Corticosteroids
Basile et al. (2017)	8.5 ^a	IgG- λ	Type I membranoproliferative glomerulonephritis	Corticosteroids Cyclosporine Azathioprine Anakinra

sCr, serum creatinine.

^a Required renal replacement therapy.

significance (MGUS), in which case there are no end organ lesion.^{7,8} In the case of Schnitzler syndrome, the association between monoclonal gammopathy and systemic manifestations is yet to be explained, and the pathogenic role of monoclonal gammopathy as either cause or consequence of the disease is unknown.

In summary, this letter presents the fourth reported case of Schnitzler syndrome with kidney manifestations. Although this is a rare disease, it is probably underdiagnosed, and more

cases are recently being reported. Moreover, it is likely that more cases of Schnitzler syndrome are left undiagnosed, given its nonspecific manifestations.

Authors' contribution

All authors have seen this version, discussed the results and contributed to the final manuscript.

Informed consent

Informed consent was obtained from the individual participant whose case was reported.

Funding

This research did not receive any specific grant from funding agencies in the public, commercial, or not-for-profit sectors.

Conflict of interest

The authors declared no potential conflicts of interest with respect to the research, authorship or publication of this article.

REFERENCES

- Gellrich FF, Günther C. Schnitzler syndrome. *Hautarzt*. 2019, <http://dx.doi.org/10.1007/s00105-019-4434-4>.
- Lipsker D, Veran Y, Grunenberger F, Cribier B, Heid E, Grosshans E. The Schnitzler syndrome: four new cases and review of the literature. *Medicine (Baltimore)*. 2001;80:37-44, <http://dx.doi.org/10.1097/00005792-200101000-00004>.
- Sokumbi O, Drage LA, Peters MS. Clinical and histopathologic review of Schnitzler syndrome: the Mayo Clinic experience (1972-2011). *J Am Acad Dermatol*. 2012;67:1289-95, <http://dx.doi.org/10.1016/j.jaad.2012.04.027>.
- Westhoff TH, Zidek W, Uharek L, Steinhoff-Georgieva J, van der Giet M. Impairment of renal function in Schnitzler's syndrome. *J Nephrol*. 2006;19:660-3.
- Iwafuchi Y, Morita T, Hata K, Nakamura A, Miyazaki S. Schnitzler syndrome complicated by membranous

nephropathy. *Clin Nephrol*. 2012;78:497-500, <http://dx.doi.org/10.5414/CN107135>.

- Basile C, Rossi L, Casucci F, et al. Kidney involvement in the Schnitzler syndrome, a rare disease. *Clin Kidney J*. 2017;10:723-7, <http://dx.doi.org/10.1093/ckj/sfx077>.
- Bridoux F, Leung N, Hutchison CA, et al. Diagnosis of monoclonal gammopathy of renal significance. *Kidney Int*. 2015;87:698-711, <http://dx.doi.org/10.1038/ki.2014.408>.
- Leung N, Bridoux F, Batuman V, et al. The evaluation of monoclonal gammopathy of renal significance: a consensus report of the International Kidney and Monoclonal Gammopathy Research Group. *Nat Rev Nephrol*. 2019;15:45-59, <http://dx.doi.org/10.1038/s41581-018-0077-4>.

Rui Barata^{a,*}, Tiago Assis Pereira^a, Dulce Carvalho^a, Filipa Cardoso^a, Maria Francisca Moraes-Fontes^b, Cândida Fernandes^c, Mário Góis^{a,d}, Helena Viana^{a,d}, Francisco Ribeiro^a, Fernando Nolasco^a

^a Nephrology Department, Hospital Curry Cabral – Centro Hospitalar Universitário de Lisboa Central, Lisbon, Portugal

^b Autoimmune Unit/Medicine 7.2, Hospital Curry Cabral – Centro Hospitalar Universitário de Lisboa Central, Lisbon, Portugal

^c Dermatology Department, Hospital de Santo António dos Capuchos – Centro Hospitalar Universitário de Lisboa Central, Lisbon, Portugal

^d Laboratory of Renal Morphology, Hospital Curry Cabral – Centro Hospitalar Universitário de Lisboa Central, Lisbon, Portugal

* Corresponding author.

E-mail address: rui.f.barata@gmail.com (R. Barata).

<https://doi.org/10.1016/j.nfro.2022.02.008>

0211-6995/© 2022 Sociedad Española de Nefrología. Published by Elsevier España, S.L.U. This is an open access article under the CC BY license (<http://creativecommons.org/licenses/by/4.0/>).

mTOR inhibitors in a patient with lupus nephritis; why not?

Inhibidores de mTOR en una paciente con nefritis lúpica ¿Por qué no?

Dear Editor:

A 31-year-old woman diagnosed with SLE in 2012 with joint (symmetrical arthritis of hands, elbows, knees and feet), skin (photosensitivity and malar rash) and serological (positive ANAs, antiRNP and antiDNA) involvement.

Three years later, she presented a nephrotic syndrome with the presence of microhematuria, and a renal biopsy was performed. Renal histology showed class IV lupus nephropathy with a high activity index. Treatment was started with steroids at a dose of 1 mg/kg and Mycophenolate Mofetil at a dose of 1.5 g/day, allowing partial remission months later, with normal renal function and proteinuria of 1 g/day.

After two and a half years of immunosuppressive treatment, the patient developed condylomas in the genitourinary region, documenting infection by HPV serotype 6 and 51. A cervical biopsy was performed showing the presence of a high-grade cervical intraepithelial neoplasia (CIN), CIN grade 2 (Fig. 1a and b). We initially decided to treat conservatively and to evaluate other therapeutic approaches depending on the evolution of the lesions. The patient was at that time being treated with Mycophenolate Mofetil at a dose of 1 g daily, hydroxychloroquine and rennin-angiotensin-aldosterone system blockade, maintaining normal renal function with proteinuria 0.6 g/day and microhematuria (10 red blood cells per field). As a consequence of the possible relationship of the infection and tumor