letters to the editor

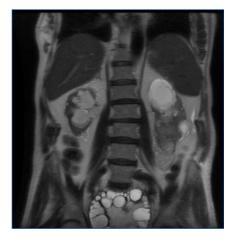

Figure 1. MRI Pelvic hydatid cyst and secondary bilateral hydronephrosis are observed.

cyst operation, haematogenous seeding occurred following rupture, with the formation of a pelvic cyst, which quietly grew over the years.

The detection of *Echinococcus granulosus* circulating antigens in serum is less sensitive than the detection of antibodies, which is the diagnostic method of choice.⁸ A negative serological test does not rule out echinococcosis, as occurred in our case. There are currently no serologic tests with sensitivity and specificity of 100%,⁸ so its result must always be compared with the radiological findings.

Chemotherapy with albendazole or mebendazole is recommended before and after surgery,⁹⁻¹¹ since it reduces the risk of peritoneal seeding and decreases cystic tension for easier removal. We conducted preoperative treatment for 2 months with albendazole and a further 4 months after surgery.

We bring attention to this case since a detailed history and a high rate of suspicion, particularly in patients from endemic areas, help to establish the diagnosis of pelvic hydatidosis.

Conflicts of interest

The authors declare that they have no conflicts of interest related to the contents of this article.

- 1. Seimenis A. Overview of the epidemiological situation on echinococcosis in the Mediterranean region. Acta Trop 2003;85:191-5.
- Horchani A, Nouira Y, Chtourou M, Kacem M, Ben Safta Z. Retrovesical hydatid disease: a clinical study of 27 cases. Eur Urol 2001;40(6):655-60.
- Gelman R, Brook G, Green J, Ben-Itzhak O, Nakhoul F. Minimal change glomerulonephritis associated with hydatid disease. Clin Nephrol 2000;53:152-5.
- Gögus C, Safak M, Baltaci S, Türkölmez K. Isolated renal hydatidosis: experience with 20 cases. J Urol 2003;169:186-9.
- Pintor E, García P, Moral JM, Barbosa JL. Resolución espontánea de un quiste hidatídico retrovesical. Enferm Infecc Microbiol Clin 2004;22(4):246-7.
- Touiti D, Ameur A, Chouhou K, Alkandry S, Oukheira H, Borki K. Hydatid cyst of the Douglas's cul-de-sac with fistula to the bladder. Report of 2 cases. Ann Urol (Paris) 2001;35:216-9.
- Senarriaga N, Loizaga A, Iriarte I, Lacasa I, Urzaiz M. Hidatidosis pelviana como ejemplo de masas pelvianas de etiología dudosa. Actas Urol Esp 2009;33:1129-32.
- Biava MF, Dao A, Fortier B. Laboratory diagnosis of cystic hydatic disease. World J Surg 2001;25:10-4.
- Shrawan K, Pankaj W, Chandramohan V. Primary retrovesical hidatidosis causing chronic renal failure. Int J Urol 2006;13:76-9.
- Sayarlioglu H, Erkoc R, Soyoral Y, Etlik O, Dogan E, Kotan C. Peritoneal hydatid cyst: an unusual cause of abdominal pain in a haemodialysis patient. Nephrol Dial Transplant 2006;21:1441-2.
- Ozbey I, Aksoy Y, Bicgi O, Polat O. Hydatid disease of the urinary tract: review of the management of 9 cases. Int Urol Nephrol 2001;33:329-34.

Laura Sánchez-Rodríguez¹, Carlos Serra-Díaz²,

Antonia Domenech-Iglesias³, Manuel Sánchez-Sanchís⁴, Luis Álvarez-Avellán¹, Ramón López-Menchero¹, M. Dolores Albero-Molina¹,

Carlos del Pozo-Fernández¹

 ¹ Sección de Nefrología. Hospital Virgen de los Lirios de Alcoy. Alicante. (Spain).
² Servicio de Cirugía General. Hospital Virgen de los Lirios de Alcoy. Alicante. (Spain). ³ Servicio de Radiología. Hospital Virgen de los Lirios de Alcoy. Alicante. (Spain).
⁴ Servicio de Urología. Hospital Virgen de los Lirios de Alcoy. Alicante. (Spain).
Correspondence: Laura Sánchez Rodríguez

Sección de Nefrología. Hospital Virgen de los Lirios de Alcoy. Polígono de Caramanxel s/n. 03804 Alcoy, Alicante. (Spain). sanchez_lau@gva.es

Sickle cell crisis and acute humoural rejection in kidney graft

Nefrologia 2013;33(2):286-8

doi:10.3265/Nefrologia.pre2012.Oct.11760

To the Editor:

Renal transplantation in patients with sickle cell anaemia has been performed successfully in recent decades;¹² however, complications due to vaso-occlusive phenomena are common and may lead to graft loss.³ The presence of procoagulant properties in patients with sickle cell anaemia is well known and this results in a prothrombotic state, a risk factor for kidney graft survival, in which thrombosis accounts for 2%-7% graft loss.

There are some alternative treatments for preventing these thrombotic phenomena. One is to maintain haemoglobin A (HbA) levels close to 85%-90% of the total, pre-oxygenation with FiO₂ at 40% for 48 hours after transplantation and avoiding periods of dehydration, hypoxia and acidosis.¹⁴

In this article, we report the case of a patient with a history of sickle cell anaemia who, following renal transplantation, presented vaso-occlusive crisis and acute humoural rejection of the graft and was successfully treated with exchange transfusion and plasmapheresis.

CASE REPORT

A 37-year-old black female with a history of sickle cell anaemia and end-

letters to the editor

stage chronic kidney failure, on haemodialysis for 6 years. She previously presented several episodes of sickle cell crises requiring multiple transfusions. In November 2010, she received a kidney transplant from a deceased donor, sharing a DR and an A, with a cold ischaemia time of 15 hours. Induction with alemtuzumab and methylprednisolone boluses was performed. During the intraoperative period, the patient showed low blood pressure, and required dopamine. The kidney graft perfusion was slow, with recovery during surgery. Postoperatively, the patient became anuric with an increase in nitrogen (Figure 1) and metabolic acidosis. Peripheral blood smear reported hypochromia, anisocytosis, microcytosis, target cells and high density lipoproteins 677, leukocytes 17 800, neutrophils 90%, lymphocytes 8%, haemoglobin 7.1, haematocrit 21%, platelets 179 000, corrected reticulocytes 5.2%. A Doppler of the graft reported good vascular perfusion but high resistance indexes. Vaso-occlusive crisis of the graft was suspected and management began with transfusions, hydroxyurea and haemodialysis. On the fifth day, biopsy was performed on the kidney graft (Figure 2); the major findings observed were infarction areas in peritubular capillaries with presence of neutrophils and erythrocyte entrapment, some with sickle cell aspect and C4d positive in 100% of the peritubular capillaries. With these findings, a diagnosis of acute humoural rejection and graft sickle cell crisis was made; treatment was performed with pulses of methylprednisolone, plasmapheresis, tacrolimus, mycophenolate and exchange transfusion, the latter as sickle cell crisis management. Ten days after transplantation, improvement in renal function was observed and renal replacement therapy was suspended. The last creatinine control, four months later, was of 1.3mg/dl.

DISCUSSION

Sickle cell anaemia is a haemoglobinopathy that is commonly found in patients of

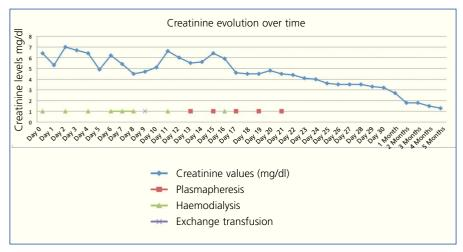

Figure 1. Creatinine values over time after renal transplant and days in which plasmapheresis (days 13, 15, 17, 19, 21), haemodialysis (days 0, 2, 4, 6, 7, 8, 11, 16) and exchange transfusion (day 9) were received.

African American origin,⁵ with an incidence of about 10%. It is caused by the replacement of valine by glutamic acid at position 6 of the beta chain in haemoglobin.⁶

Kidney graft losses in patients with sickle cell anaemia were observed as early as 2-6 weeks after transplantation. One study found that 35% of these patients had graft loss, of which 45% was secondary to rejection, 10% due to sickle cell crisis and 45% due to death.¹ In other large series a one-year survival rate of 67%⁷ is reported, which suggests that vaso-occlusive crises and/or thrombosis may also be responsible for kidney graft losses.¹

In renal transplanted patients with a history of sickle cell anaemia, kidney graft is susceptible to develop polymerisation of HbS and morphological alteration of erythrocytes.¹ The pathogenesis of vascular occlusion is complex and multifactorial, the main associated factors being hypoxia, acidosis and low flow occurring in the peritransplant period; this initiates the activation of the endothelium with release of vasoactive products, increased leukocyte adhesion

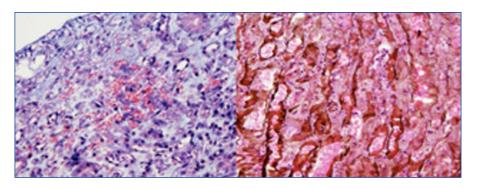

Figure 2. Renal biopsy study.

Left: Masson's trichrome stain. The characteristics of erythrocytes are clearly observed in areas of recent haemorrhage and ischaemia. Right: methenamine 20x silver staining. Note the presence of polymorphonuclear neutrophils in peritubular capillaries extending to the interstitium. Immunofluorescence studies showed intense reactivity for C4d in 100% of the peritubular capillaries in ischaemic areas and preserved areas.

letters to the editor

and higher procoagulant activity, which leads to an inflammatory response and vascular occlusion.¹

This response typically comes within hours or days of renal transplantation and it may be another form of endothelial damage, with rejection being a secondary complication of said damage, rather than a primary event¹; but there are reports suggesting that a mild to moderate rejection may lead to reduced oxygen levels and therefore an increase in the malformation of erythrocytes in renal microcirculation.⁸

This case report highlights the importance of vaso-occlusive crisis as a risk factor for early kidney graft loss in patients with sickle cell anaemia. In our population, it is common to find patients with this component, whether as sickle cell trait or its full form. For this reason, good clinical history knowledge in African-American patients and avoiding preventable prothrombotic events, such as periods of prolonged cold ischaemia, dehydration, hypoxia and acidosis during renal transplantation could be important measures for reducing early graft loss. Once the graft vaso-occlusive crisis occurs, it is necessary to initiate aggressive treatment in which multiple transfusions of erythrocytes and exchange transfusion should be considered to prevent graft ischaemia. In addition, the locating and treatment of rejection, which is common in this group of patients, is important in preventing its loss.

Conflicts of interest

The authors declare that they have no conflicts of interest related to the contents of this article.

- Kim L, Garfinkel MR, Chang A, Kadambi PV, Meehan SM. Intragraft vascular occlusive sickle crisis with early renal allograft loss in occult sickle cell trait. Hum Pathol 2011;42(7):1027-33.
- Saxena AK, Panhotra BR, Al-Ghamdi AM. Should early renal transplantation be deemed necessary among patients with end-stage sickle cell nephropathy who are receiving hemodialytic therapy? Transplantation 2004;77(6):955-6.
- Fischer GB, da Rosa ACM. Thrombosis after kidney transplantation. Blood Coagul Fibrinolysis 2009;20(6):456-7.
- Nath J, McDaid J, Bentall A, Ball S, Ready A, Inston N. Sickle cell and renal transplant: a national survey and literature review. Exp Clin Transplant 2012;10(1):1-7.
- López Revuelta K, Ricard Andrés MP. Kidney abnormalities in sickle cell disease. Nefrologia 2011;31(5):591-601.
- Messent M. Exchange transfusion is not required for sickle cell trait patients undergoing cardiopulmonary bypass. J

Cardiothorac Vasc Anesth 2004;18(5):666-7.

- O'Rourke EJ, Laing CM, Khan AU, Hussain R, Standish R, Buscombe JR, et al. The case. Allograft dysfunction in a patient with sickle cell disease. Kidney Int 2008;74(9):1219-20.
- Chatterjee N, Lundberg D, Berne V, Angeles L. Sickle cell trait: possible contributory failury cause of renal allograft. Urology 1978;11(3):266-8.

John F. Nieto-Ríos¹, Lina M. Serna-Higuita¹, Ana K. Serrano-Gayubo², Arbey Aristizabal-Alzate¹, Catalina Ocampo-Kohn¹, Rafael Andrade-Pérez³, Gustavo Zuluaga-Valencia⁴ ¹ Unidad de Nefrología. Hospital Pablo Tobón

Uribe. Medellín, Antioquia (Colombia). ² Unidad de Nefrología. Facultad de Medicina. Universidad de Antioquia. Medellín, Antioquia (Colombia).

 ³ Departamento de Patología. Fundación Santa Fe. Bogotá, Antioquia (Colombia).
⁴ Departamento de Nefrología. Hospital Pablo Tobón Uribe. Medellín, Antioquia (Colombia).
Correspondence: Lina M. Serna Higuita Unidad de Nefrología.

Hospital Pablo Tobón Uribe, Transversal 39 a número 71-57, apto. 501, edificio Cantabria Real. Medellín, Antioquia, Colombia. Im.serna@hotmail.com