clearance 48ml/min; total proteins 4.6g/dl; albumin 1.2g/dl. Protein profile compatible with nephrotic syndrome. Cholesterol: 484mg/dl. Triglycerides: 180mg/dl. LDL: 386mg/dl. Autoimmunity and complement within normal ranges. Negative circulating immune complexes. TSH: 10.17mU/l, T4: Anti-microsomal 0.78mg/dl. antibodies: 84U/ml. Antithyroglobulin antibodies: 4U/ml. Anti-TSH receptor antibodies: 1.6U/l. Proteinuria to 10g/24 hours. An ultrasound-guided renal biopsy was performed with an anatomopathological result of membranous glomerulonephritis. The gynaecological study was normal, as was the abdominal ultrasound and the thoracic-abdominal-pelvic CT scan. Membranous glomerulonephritis probably secondary to Hashimoto's thyroiditis was diagnosed and treatment with levothyroxine, statin and dual blockade of the reninangiotensin system was commenced.

During follow-up, treatment had to be suspended with ACE inhibitors due to intolerance, despite which there was a progressive decline in proteinuria up to values of 1.5g/24 hours after 6 months of hormonal treatment, and TSH, T3 and T4 figures normalised.

Hashimoto's thyroiditis treatment is not clear; hormone substitution therapy is recommended in cases of thyroiditis with clinical repercussion, although there is no clear consensus in the subclinical cases.<sup>3</sup> Our case shows how normalisation of the thyroid hormone values by administering levothyroxine has a linear repercussion in relation to the proteinuria detected. Even so, not all the cases described present this relationship.<sup>4</sup>

Lastly, we deem it necessary, as other authors have stated, to perform an analysis of the thyroid hormones in every patient with nephrotic syndrome as part of an aetiological screening process.<sup>5</sup>

 Verger MF, Droz D, Vantelon J. Maladies thyroïdiennes autoinmunes associées à

- une néphropatie glomérulaire. Presse Med 1983:12:83-6.
- Taniguchi Y, Yorioka N, Katsutani M, Nagano R, Yokuyama R, Okubo M, et al. Hemophagocytic syndrome in a patient with Hashimoto's thyroiditis and membranous nephritis. Nephron 1999;1:246-7.
- Foz Sala M, Lucas Martín A, et al. Enfermedades del tiroides. Medicina Interna. En: Farreras-Rodman (ed.). 14.ª edición; vol II. Barcelona: Elsevier;2357-8.
- Rodríguez P, Gómez Campderá FJ, García de Vinuesa MS, Niembro E, Rodríguez M, Luño J, et al. Nefropatía membranosa asociada a tiroiditis autoinmune. Nefrologia 1996;16(6)558-61
- Peña Porta JM, González Igual J, Vicente de Vera Floristán C. Tiroiditis autoinmune, hipotiroidismo subclínico y síndrome nefrótico por nefropatía membranosa. Nefrologia 2008;28(5):572-3.

## C. Ruiz-Zorrilla López, B. Gómez Giralda, A. Rodrigo Parra, A. Molina Miguel

Nephrology Department.

Río Hortega University Hospital. Valladolid, Spain.

**Correspondence:** Carlos Ruiz-Zorrilla López Sección de Nefrología.

Hospital Universitario Río Hortega. Valladolid. carlosruizzorrilla@hotmail.com

## "Horseshoe kidney", renal adenocarcinoma and nephrotic syndrome

Nefrologia 2010;30(5):596-8 doi:10.3265/Nefrologia.pre2010.Jul.10550

## Dear Editor.

"Horseshoe" kidney (HK) is one of the most common congenital malformations of the genitourinary system. It is often associated with other renal or extrarenal anomalies, among which are tumours and several types of glomerular diseases. We describe a patient with HK, renal adenocarcinoma (RAC) and nephrotic syndrome with morphological substrate of focal segmental glomerulosclerosis

(FSG) as well as the possible relationship between the two.

We present the case of a 38-year-old male patient referred for nephrotic syndrome. He is a smoker, has Hodgkin's disease and ischaemic heart disease. He is found to have a HK in a routine ultrasound.

A week before admittance (October 2007), he starts showing symptoms of oedemas. The biochemistry showed: proteinuria 18g/24h, serum albumin 2.1g/dl and hyperlipaemia, associated with microhematuria and 1.6mg/d1. serum creatinine Examination results: blood pressure 103/60mmHg, body mass index 21kg/m<sup>2</sup> and generalised oedemas. Normal haemogram and coagulation study. ANA, anti-DNA, ANCAS. anti-MBG antibodies. cryoglobulins, lupus anticoagulant, anticardiolipin antibodies hepatitis B and C antivirus antibodies as well as human immunodeficiency virus (HIV), all negative. The ultrasound and CT scan confirmed HK, with a tumour on the upper pole of the right kidney (Figure 1a). The cystography was normal. nephrectomy with exeresis of the inferior isthmus is performed. there Following surgery localised bleeding and partially recovered acute renal failure (creatinine 3mg/dl).

The piece removed in the nephrectomy measured 14x6cm with a tumour measuring 4x4.5cm. The microscopic study confirms renal adenocarcinoma with a pattern of chromophobe and eosinophilic cells (Figure 1b). The renal vein was not infiltrated.

The optical microscope study of an adjacent wedge displayed larger glomeruli, some of which were hyalinised. In the rest, there was an increase in the mesangial matrix and capillary collapse with several foam cells, interstitial fibrosis and infiltration of inflammatory cells. Mesangial and parietal deposits of IgM and C3 were

Table 1. "Horseshoe" kidney and glomerular diseases

Authors (references)	Age (years)	Sex	Creatinine (mg/dl)	Proteinuria	Tipe of glomerulopathy	Other alterations	Comments
Kayatas et al. <sup>3</sup>	23	М	0,9	9.2 g/24 h	Focal glomerulosclerosis	-	-
	28	М	0,8	5.8 g/24 h	Segmental .		
Fujimoto et al. <sup>5</sup>	48	М	0,7	0.6 g/24 h	Membranous amyloidosis	Complement activation and HCV infection	Treatment not indicated
Matyus et al. <sup>6</sup>	38	М	210 µmol/l	9 g/24 h	Membranoproliferative (cryoglobulinaemia)	HCV antibodies	Steroid treatment, cyclophosphamide cyclosporin and interferon
Kavukcu et al. <sup>7</sup>	8	F	0,8	50 mg/m²/h	Membranoproliferative diffuse	Goitre	Steroid treatment and cyclophosphamide
Alagozlu et al.º	18	F	0,8	8-14 g/24 h	Membranous	None	Treated with steroids and enalapril
Chen <sup>9</sup>	20	М	0,9	300 mg%	Membranous	-	Steroid treatment
García-Agudo et al.¹º	68	F	4,9	>4 g/24 h	AA amyloidosis	Adenocarcinoma and hypothyroidism	AA amyloidosis
Abson et al.11	52	М	1,5	7.7-14.4	Glomerulosclerosis focal and sclerosis	hypothyroidism	Treated with cyclosporin

detected in the immunofluorescence with segmental and focal distribution (Figure 1c and Figure 1d).

The patient maintained nephrotic syndrome in subsequent check-ups, which was treated with simvastastin, dicumarol, losartan and prednisone. presented high digestive haemorrhage and spontaneous peritonitis in the following months, improved with medical treatment and discontinuation of steroids. The clinical and biochemical nephrotic syndrome is maintained with progressive deterioration in kidney function, nephrogenic anaemia and hypothyroidism, pending dialysis.

HK can be associated with several renal tumours. Over 200 cases have been reported of which RAC is a distinguishing feature.<sup>2,4</sup> However, other types of tumours have been described such as transitional cell carcinoma, Wilms' tumour, nephroblastoma, carcinoid, sarcoma

and oncocytoma. Urinary stasis, infections and abnormal embryogenesis

may also be involved in its pathogenesis.

597

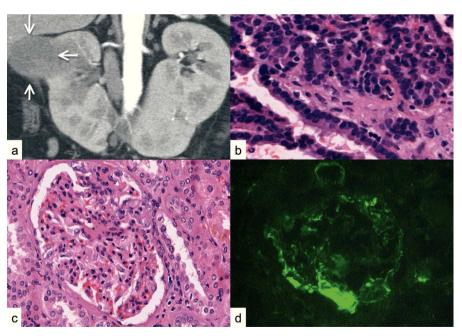

**Figure 1.** a) Abdominal CT: horseshoe kidney with mass on the upper pole of the right kidney (arrows), b) renal adenocarcinoma with tumour cells with papillary structures, c) large glomeruli with thickening of the capillary wall, d) mesangial and parietal IgM deposits with segmental distribution

Nefrologia 2010;30(5):588-98

## letters to the editor

The association between HK and several glomerular diseases has also been reported (Table 1).3,5-11 In certain cases, this association is a coincidence,5,6 but in other cases it is believed that the HK predisposes the glomerular diseases because it facilitates immune complex deposition.7-9 In our case, we demonstrated the presence of corticoresistant FSG, with glomerulomegaly, not associated with obesity or vesicoureteral reflux. Although it has been accepted that FSG secondary to hyperfiltration does not develop complete nephrotic syndrome despite massive proteinuria,12 our case would not be considered under this rule.

Lastly, several renal or extrarenal tumours could be associated with several types of glomerulopathies: with minimal changes, IgA nephropathy, membranous, extracapillary proliferative and amyloidosis. 10,13-15 Most authors that have described the association between RAC and FSG reach the conclusion that the most determining factor is glomerular hyperfiltration due to reduction of functioning renal mass, as we believe has occurred with our patient.

To summarise, HK can be associated with RAC and nephrotic syndrome with FSG secondary to hyperfiltration which evolves towards chronic renal failure.

 Waters AM, Rosenblum ND. Renal ectopic and fusion anomalies. UpToDate. En: Basow DS (ed.). Waltham, MA: UpToDate, 2009.

- Rubio J, Regalado R, Sánchez F, Chéchile G, Huguet J, Villavicencio H. Incidence of tumoral pathology in horseshoe kidneys. Eur Urol 1998;33:175-9.
- Kayatas M, Urun Y. Two cases with horseshoe kidney in association with nephrotic syndrome: is there a causal relationship between two conditions? Ren Fail 2007:29:517-8.
- Stimac G, Dimanovski J, Ruzic B, Spajic B, Kraus O. Tumors in kidney fusion anormalies-report of five cases and review of the literature. Scand J Urol Nephrol 2004;38:485-9.
- Fujimoto S, Hirayama N, Uchida T, Iemura F, Yamamoto Y, Eto T, et al. Horseshoe kidney and membranous glomerulonephritis with cold activation of complement. Intern Med 1992;31:625-8.
- 6 Matyus J, Kovacs J, Ujhelyi L, Karpati I, Dalmi L, Kakuk G. Interferon therapy in cryoglobulinemic membranoproliferative glomerulonephritis associated with hepatitis C virus infection. Orv Hetil 1996;137:2527-30
- Kavukçu S, Sahin B, Turkmen M, Soylu A, Lebe B, Buyukgebiz A. Horseshoe kidney with mesangioproliferative glomerulonephritis and goiter. Turk J Pediatr 2003;45:350-2.
- Alagözlü H, Candan F, Gultekin F, Bulut E, Elagoz S. Horseshoe kidney and nephrotic syndrome due to idiopathic membranous nephropathy. Intern Med 2001;40:1259-60.
- 9. Chen A, Ko WS. Horseshoe kidney and membranous glomerulonephropathy. Nephron 1990;54:283-4.
- García-Agudo R, Moyano MJ, Aoufi S, Milán JA. Amiloidosis AA en paciente con hipernefroma sobre riñón en herradura. Nefrologia 2008;28:109-10.
- 11. Abson C, Jones M, Palmer A, Persey M,

- Gabriel R. Horseshoe kidney, focal and sclerosing glomerulonephritis and primary hypothyroidism. Nephron 1991;58:124.
- 12 Praga M, Morales E, Herrero JC, Pérez Campos A, Domínguez-Gil B, Alegre R, et al. Absence of hypoalbuminemia despite massive proteinuria in focal segmental glomerulosclerosis secondary to hyperfiltration. Am J Kidney Dis 1999;33:52-8.
- 13. Thorner P, McGraw M, Weitzman S, Balfe JW, Klein M, Baumal R. Wilms' tumor and glomerular disease. Occurrence with features of membranoproliferative glomerulonephritis and secondary focal, segmental glomerulosclerosis. Arch Pathol Lab Med 1984;108:141-6.
- 14. Cullis B, D'Souza R, Simpson R, Pocock R. Bilateral collecting duct carcinoma presenting with tumour associated nephritis and end-stage renal failure. A case report and review of the literature. Int Urol Nephrol 2004;36:11-4.
- Ejaz AA, Geiger XJ, Wasiluk A. Focal segmental glomerulosclerosis in kidney resected for renal cell carcinoma. Int Urol Nephrol 2005;37:345-9.

F. Rivera<sup>1</sup>, G. Caparrós<sup>1</sup>, C. Vozmediano<sup>1</sup>, M. Bennouna<sup>1</sup>, S. Anaya<sup>1</sup>, M.D. Sánchez de la Nieta<sup>1</sup>, M. García Rojo<sup>2</sup>, J. Blanco<sup>2</sup>

- <sup>1</sup> Nephrology Department. Ciudad Real General Hospital: Ciudad Real, Spain.
- <sup>2</sup> Anatomical Pathology Department. Ciudad Real General Hospital: Ciudad Real, Spain.
- <sup>3</sup> Anatomical Pathology Department. San Carlos Clinical Hospital. Madrid, Spain

**Correspondence:** F. Rivera Servicio de Nefrología.

Hospital General de Ciudad Real. Ciudad Real. friverahdez@senefro.org

Enviado a Revisar: 17 Jul. 2010 | Aceptado e 19 Jul. 2010